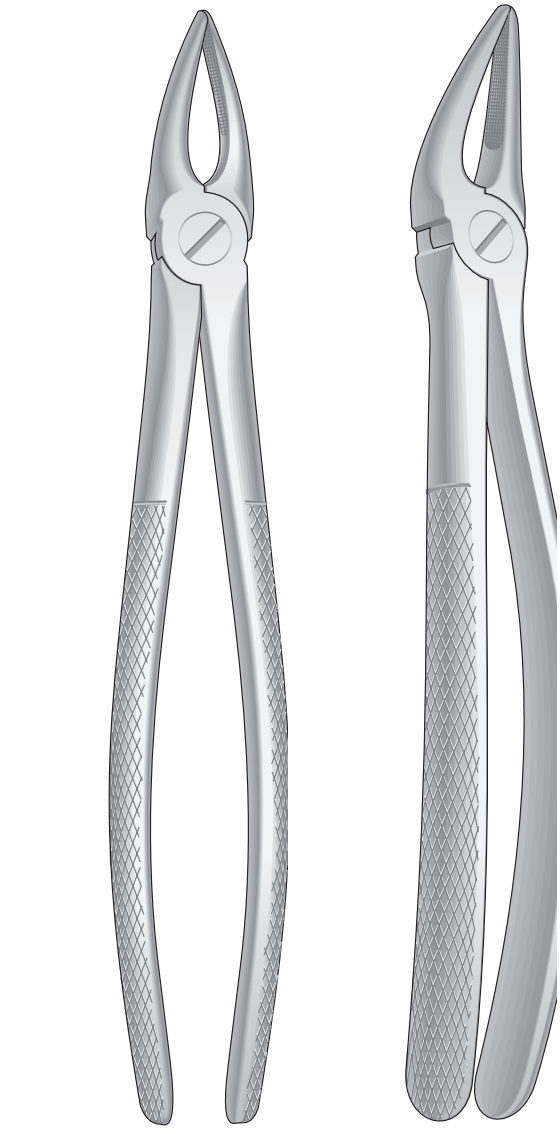
13 Extracting Forceps



Zahnzangen · Pinze per estrazione
Pinzas de extracción · Daviers

Extracting forceps are dental instruments used to remove teeth from the socket. The forceps are shaped and designed to remove particular teeth from the upper (maxilla) and lower (mandible) positions.

EXCEEDING EXPECTATIONS

We are committed to supplying you innovative products.

QUOTATION SERVICES

We will specify, code and price your requirements using our extensive product library, which enables us to cross-reference most products.

QUALITY

All instruments supplied by Vital Surgical Instruments conform to the highest European and international standards.

Zahnzangen, Englische Form
Extracting Forceps, English Pattern
Pinze per estrazione, Forma Inglese
Pinzas da extracción, Forma Inglesa
Daviers, Forme Anglaise

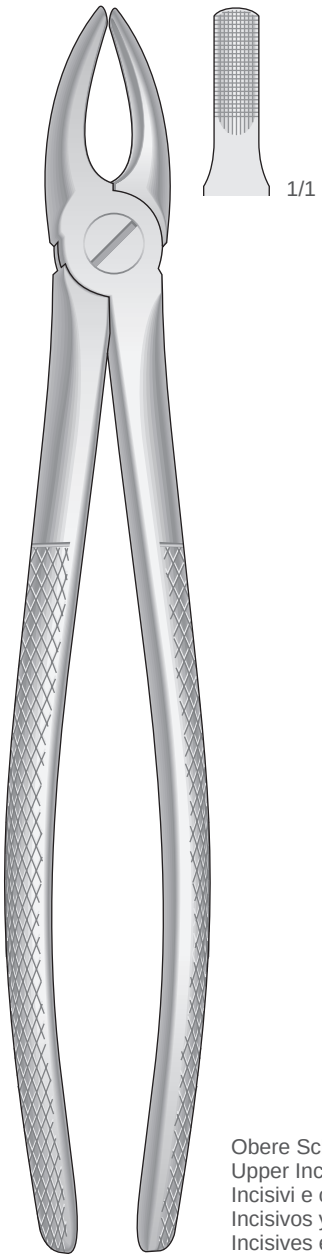


Fig. 1
13-100-01

Obere Schneide- und Eckzähne
Upper Incisors and cuspids
Incisivi e canini superiori
Incisivos y caninos superiores
Incisives et canines supérieures

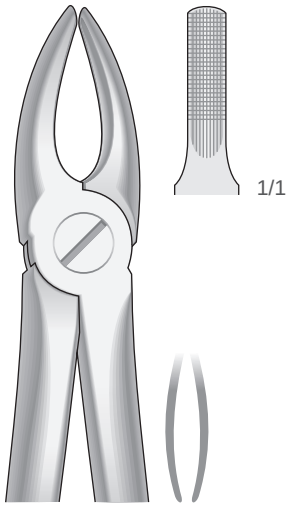


Fig. 2
13-100-02

Obere Schneide- und Eckzähne
Upper Incisors and cuspids
Incisivi e canini superiori
Incisivos y caninos superiores
Incisives et canines supérieures

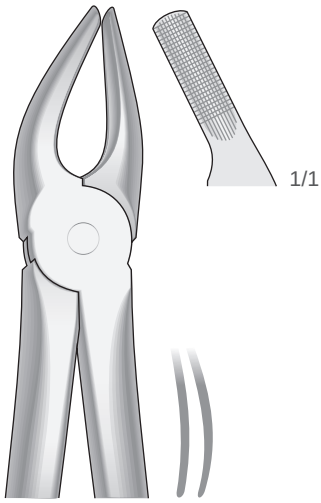


Fig. 7
13-100-07

Obere Prämolaren
Upper premolars
Premolari superiori
Premolares superiores
Prémolaires supérieures

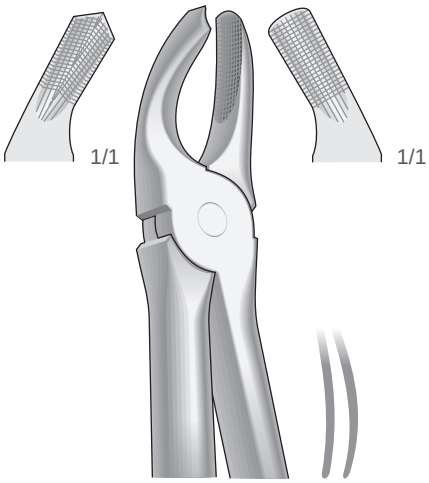


Fig. 17
13-100-17

Obere Molaren, rechts Upper molars, right
Molari superiori, destra
Molares superiores, derechos
Molaires supérieures, droites

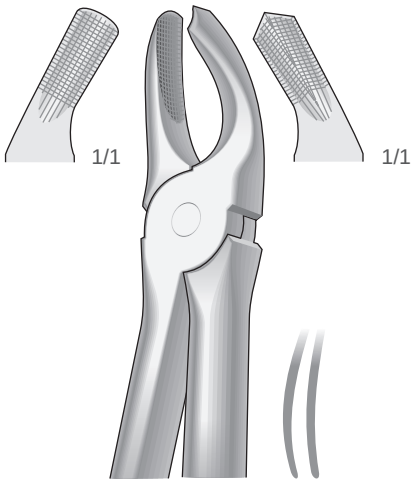
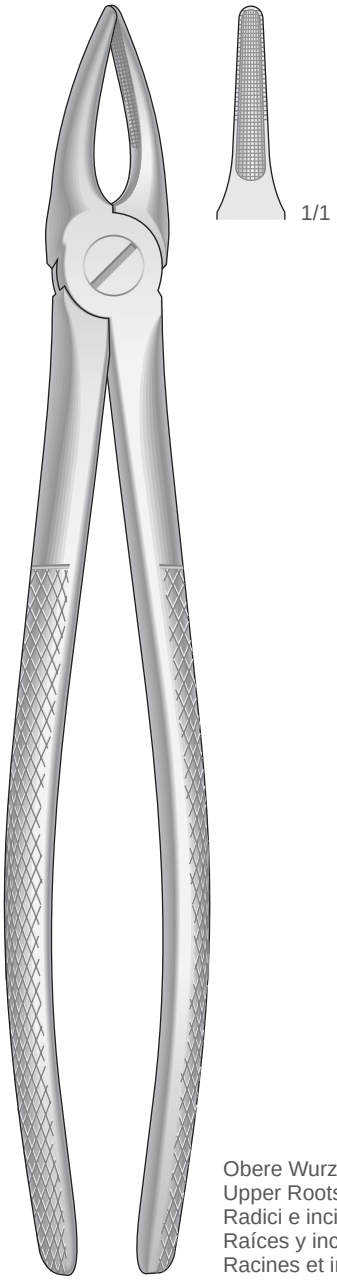


Fig. 18
13-100-18

Obere Molaren, links
Upper molars, left
Molari superiori, sinistra
Molares superiores, izquierdos
Molaires supérieures, gauches

Zahnzangen, Englische Form
Extracting Forceps, English Pattern
Pinze per estrazione, Forma Inglese
Pinzas da extracción, Forma Inglesa
Daviers, Forme Anglaise



Obere Wurzeln und Schneidezähne
Upper Roots and incisors
Radici e incisivi superiori
Raíces y incisivos superiores
Racines et incisives supérieures

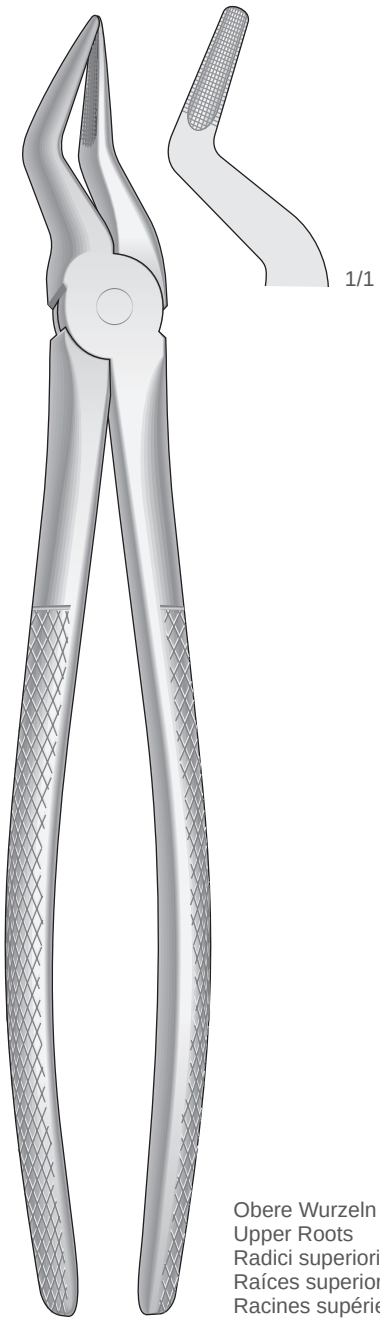
Fig. 29
13-100-29



Obere Wurzeln
Upper Roots
Radici superiori
Raíces superiores
Racines supérieures

Fig. 30
13-100-30

Zahnzangen, Englische Form
Extracting Forceps, English Pattern
Pinze per estrazione, Forma Inglese
Pinzas da extracción, Forma Inglesa
Daviers, Forme Anglaise



Obere Wurzeln
Upper Roots
Radici superiori
Raíces superiores
Racines supérieures

Fig. 51
13-110-51

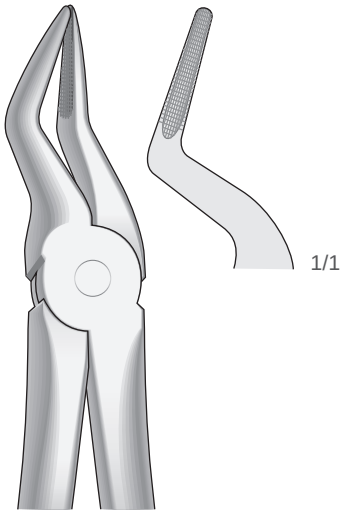


Fig. 51A
13-110-51A

Obere Wurzeln
Upper Roots Radici
superiori Raíces
superiores Racines
supérieures

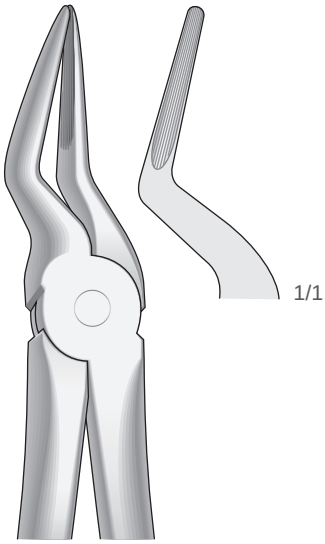


Fig. 51AL
13-110-51L

Obere Wurzeln
Upper Roots Radici
superiori Raíces
superiores Racines
supérieures

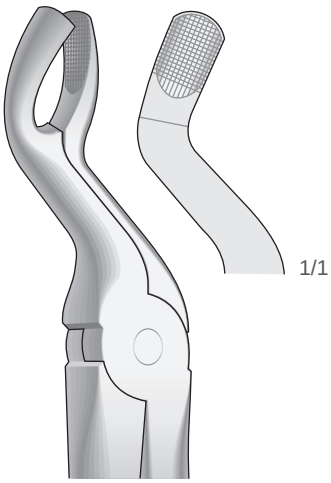


Fig. 67A
13-110-67A

Obere Dritte Molaren - Für Obere Weisheitszähne
Upper molars - For Upper wisdom teeth
Ottavi superiori - Per denti del giudizio superiori
Molares superiores - Para muelas del juicio superiores
Molaires supérieures - Pour dents de sagesse supérieures

Zahnzangen, Englische Form
Extracting Forceps, English Pattern
Pinze per estrazione, Forma Inglese
Pinzas da extracción, Forma Inglesa
Daviers, Forme Anglaise

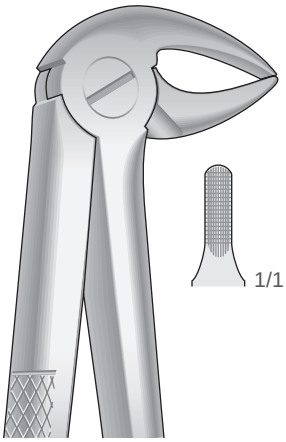


Fig. 33
13-120-33

Untere Prämolaren, Schneidezähne und Wurzeln
Lower incisors, premolars and roots
Incisivi, premolari e radici inferiori
Incisivos, premolares y raíces inferiores Incisives, prémolaires et racines inférieures

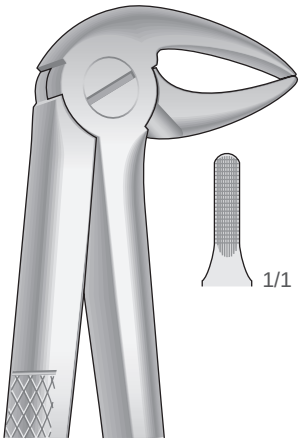


Fig. 33A
13-120-33A

Untere Wurzeln, schlankes Maul Lower roots, Slender jaw
Radici inferiori, morso stretto
Raíces inferiores, boca estrecha
Racines inférieures, avec un bec très fin



Untere Eckzähne und Prämolaren
Lower cuspids and premolars
Canini e premolari inferiori
Caninos y premolares inferiores
Canines et prémolaires inférieures

Fig. 13
13-120-13

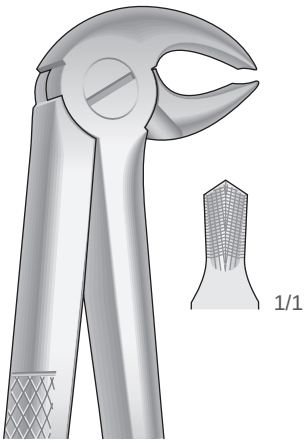


Fig. 22
13-120-22

Untere Molaren
Lower molars
Molari inferiori
Molares inferiores
Molaires inférieures

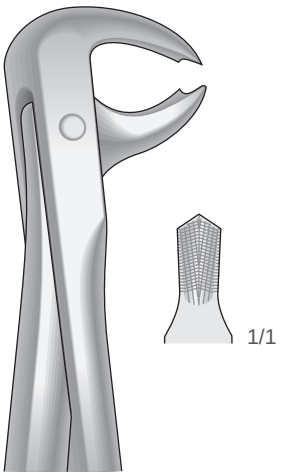


Fig. 73
13-120-73

Untere Molaren
Lower molars
Molari inferiori
Molares inferiores
Molaires inférieures

Zahnzangen, Englische Form
Extracting Forceps, English Pattern
Pinze per estrazione, Forma Inglese
Pinzas da extracción, Forma Inglesa
Daviers, Forme Anglaise

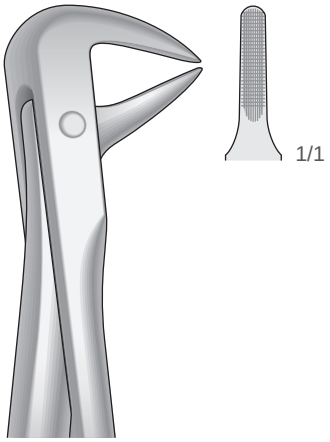
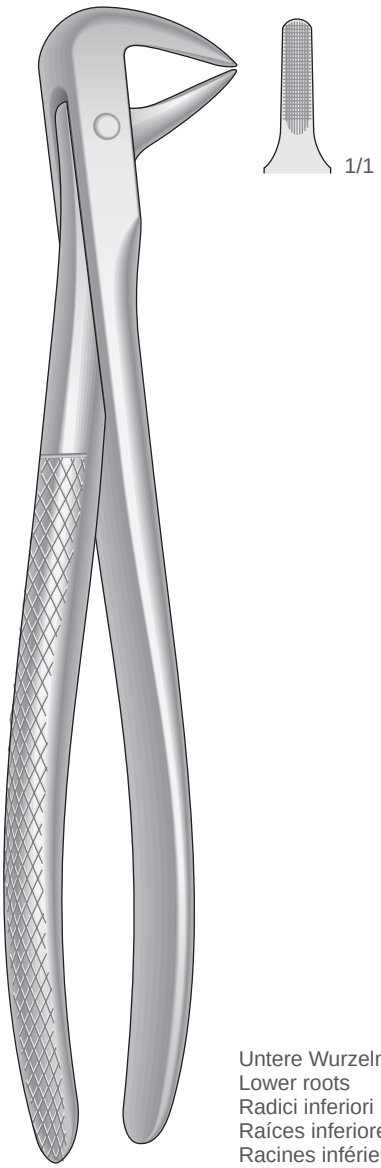


Fig. 74N
13-130-74N

Untere Wurzeln, schneide-und Eckzähne
Lower roots, Incisors and bicuspids
Radici, incisivi e canini inferiori
Raíces, incisivos y caninos inferiores
Racines, incisives et canines inférieures



Untere Wurzeln
Lower roots
Radici inferiori
Raíces inferiores
Racines inférieures

Fig. 74
13-130-74

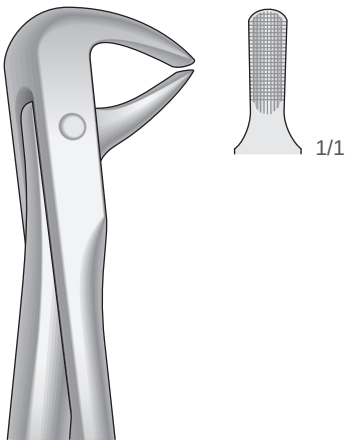


Fig. 75
13-130-75

Untere Eckzähne und Prämolaren
Lower Cuspids and bicuspids
Canini e premolari inferiori
Caninos y premolares inferiores
Canines et prémolaires inférieures

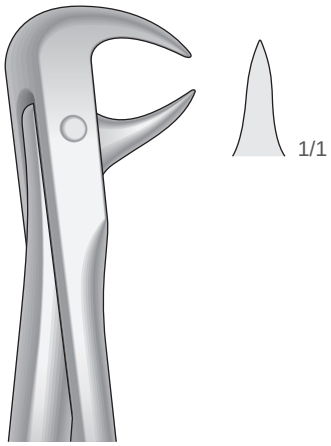


Fig. 86A
13-130-86A

Untere Molaren
Lower molars
Molari inferiori
Molares inferiores
Molaires inférieures

Zahnzangen, Englische Form
Extracting Forceps, English Pattern
Pinze per estrazione, Forma Inglese
Pinzas da extracción, Forma Inglesa
Daviers, Forme Anglaise

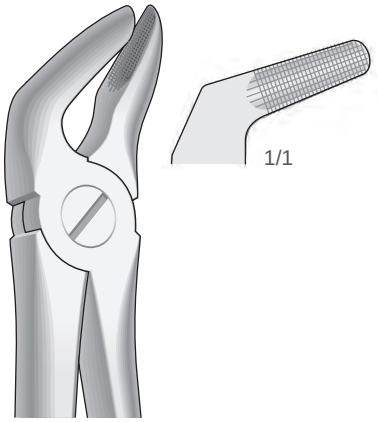


Fig. 8
13-140-8

Untere Prämolaren
Lower premolars
Premolari inferiori
Premolares inferiores
Prémolaires inférieures

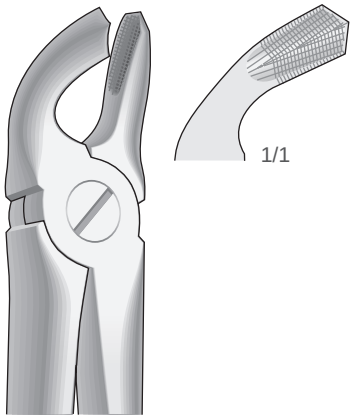
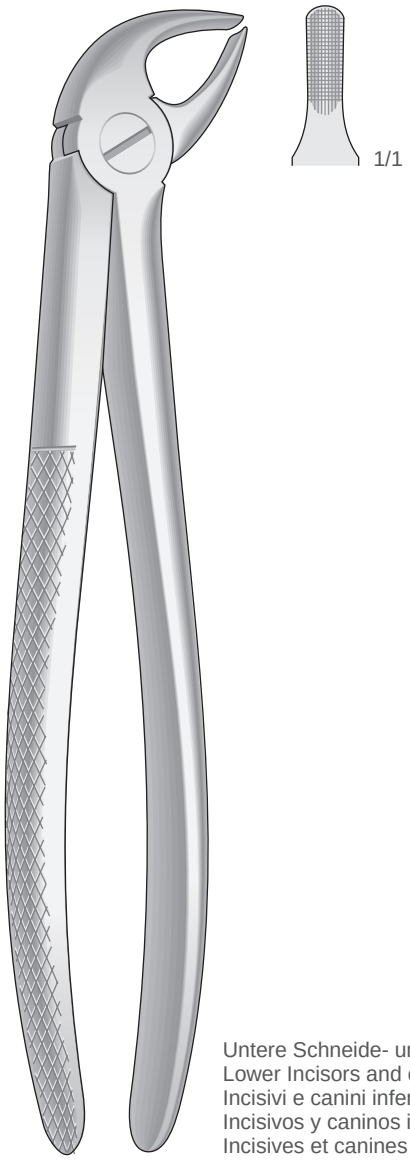


Fig. 21
13-140-21

Untere Weisheitszähne und Molaren
Lower wisdom teeth and molars
Denti del giudizio e molari inferiori
Muelas del juicio y Molares inferiores
Dents de sagesse et molaires inférieures



Untere Schneide- und Eckzähne
Lower Incisors and cuspids
Incisivi e canini inferiori
Incisivos y caninos inferiores
Incisives et canines inférieures

Fig. 4
13-140-4

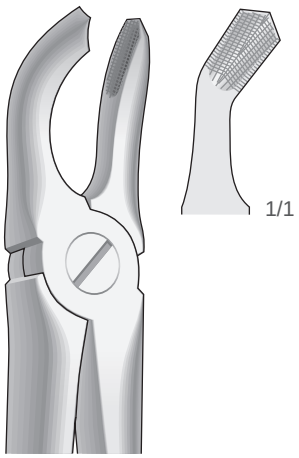


Fig. 79
13-140-79

Untere Weisheitszähne
Lower wisdom teeths Denti
del giudizio inferiori Muelas
del juicio inferiores Dent de
sagesse inférieures

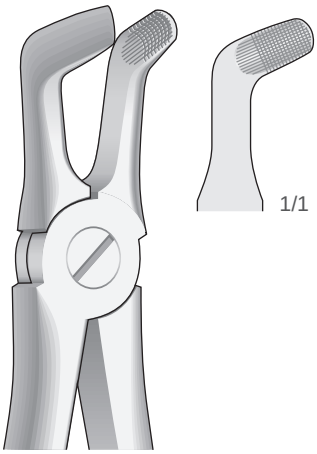
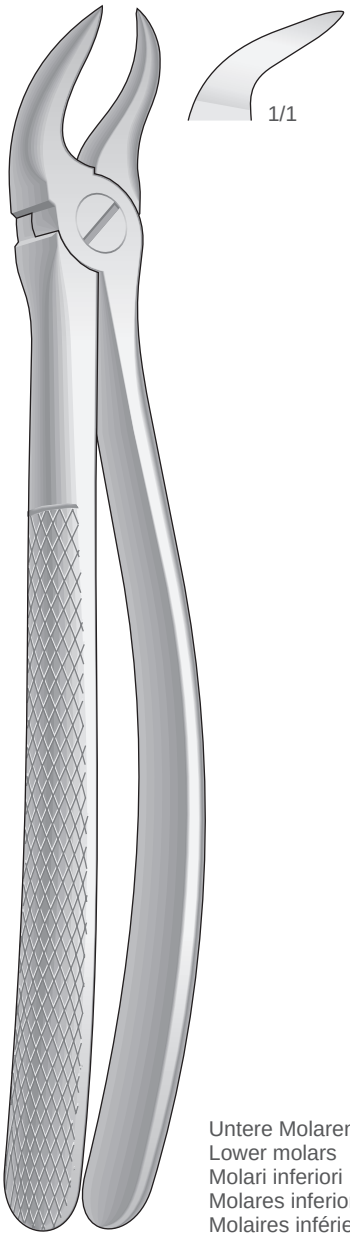


Fig. 79A
13-140-79A

Untere Molaren und Weisheitszähne
Lower molars and wisdom teeths
Molari e denti del giudizio inferiori
Molares y muelas del juicio inferiores
Molaires et dent de sagesse inférieures

Zahnzangen, Englische Form
Extracting Forceps, English Pattern
Pinze per estrazione, Forma Inglese
Pinzas da extracción, Forma Inglesa
Daviers, Forme Anglaise



Untere Molaren
Lower molars
Molari inferiori
Molares inferiores
Molaires inférieures

Fig. 87
13-150-87

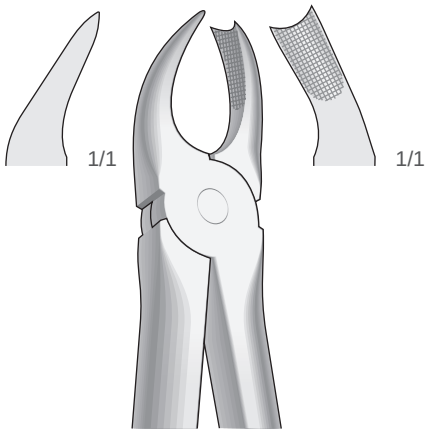


Fig. 89
13-150-89

Obere Molaren, rechts Upper molars, right
Molari superiori, destra
Molares superiores, derechos
Molaires supérieures, droites

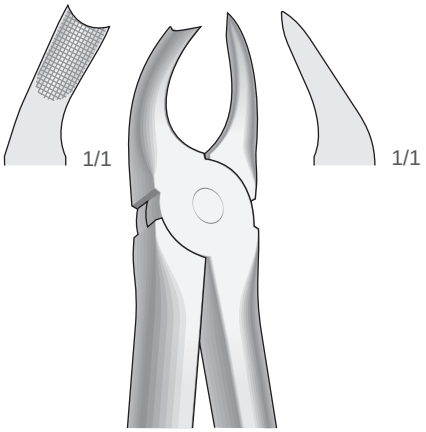
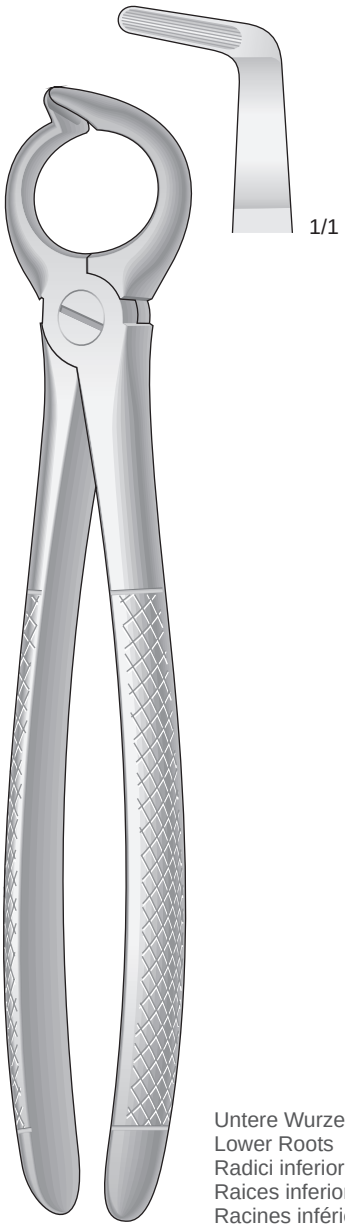


Fig. 90
13-150-90

Obere Molaren, links
Upper molars, left
Molari superiori, sinistra
Molares superiores, izquierdos
Molaires supérieures, gauches

Zahnzangen, Englische Form
Extracting Forceps, English Pattern
Pinze per estrazione, Forma Inglese
Pinzas da extracción, Forma Inglesa
Daviers, Forme Anglaise



Untere Wurzeln
Lower Roots
Radici inferiori
Raices inferiores
Racines inférieures

Fig. 68
13-160-68

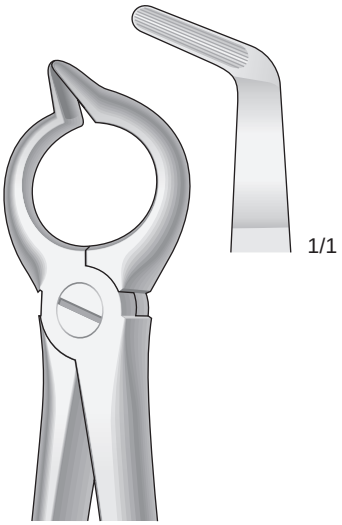


Fig. 68A
13-160-68A

Untere Wurzeln
Lower Roots
Radici inferiori
Raices inferiores
Racines inférieures

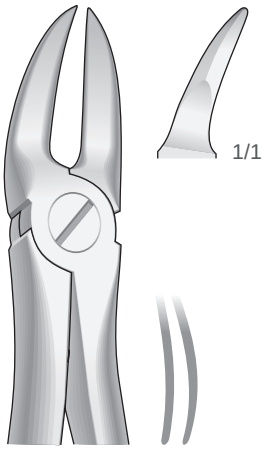


Fig. 55
13-160-55

Zum Trennen oberer Molarenwurzeln
For separating upper molar roots
Per radici dei molari superiori, presa in profondità
Para partir raices de molares superiores, profundo
Pour séparer les racines des molaires supérieures

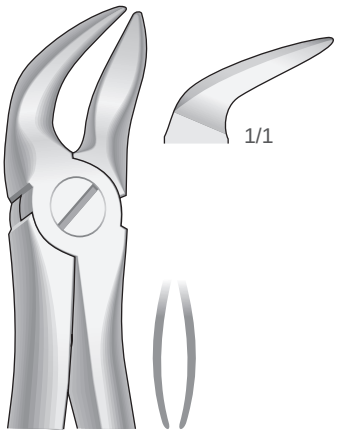
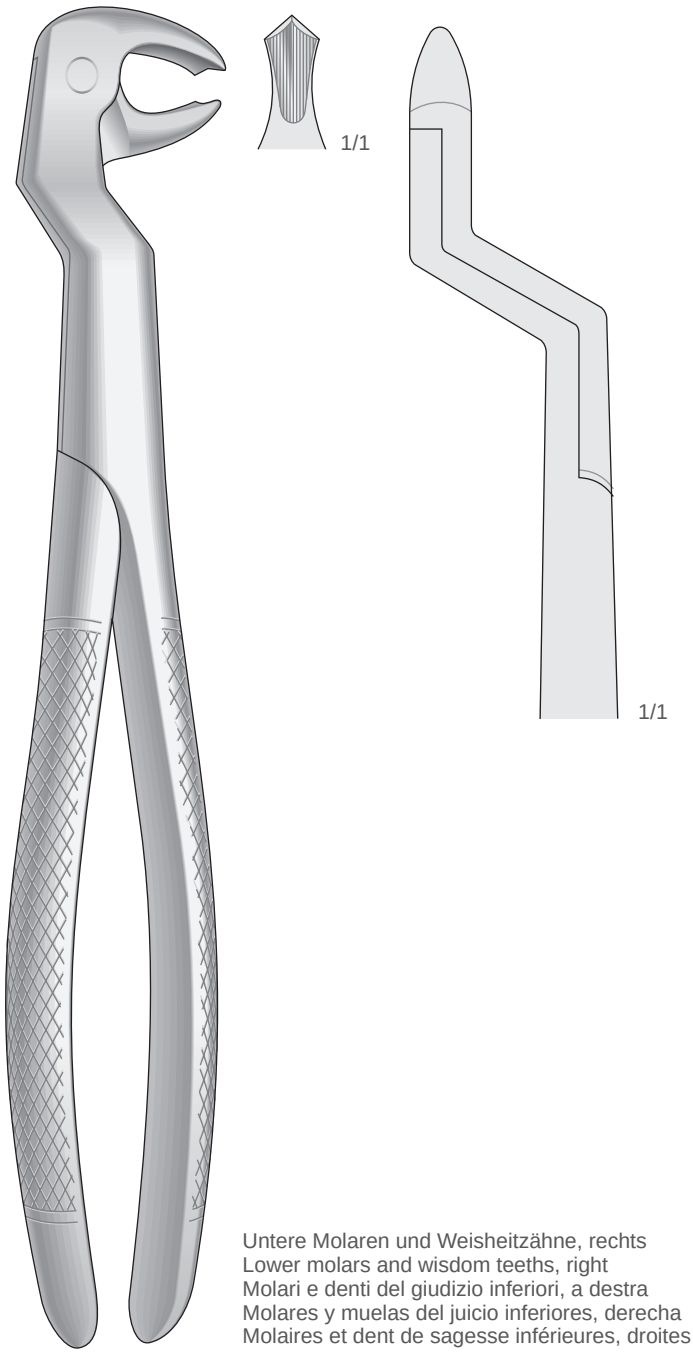


Fig. 56
13-160-56

Zum Trennen Unterer Molarenwurzeln
For separating lower molar roots
Per radici dei molari inferiori, presa in profondità
Para partir raices de molares inferiores, profundo
Pour séparer les racines des molaires inférieures

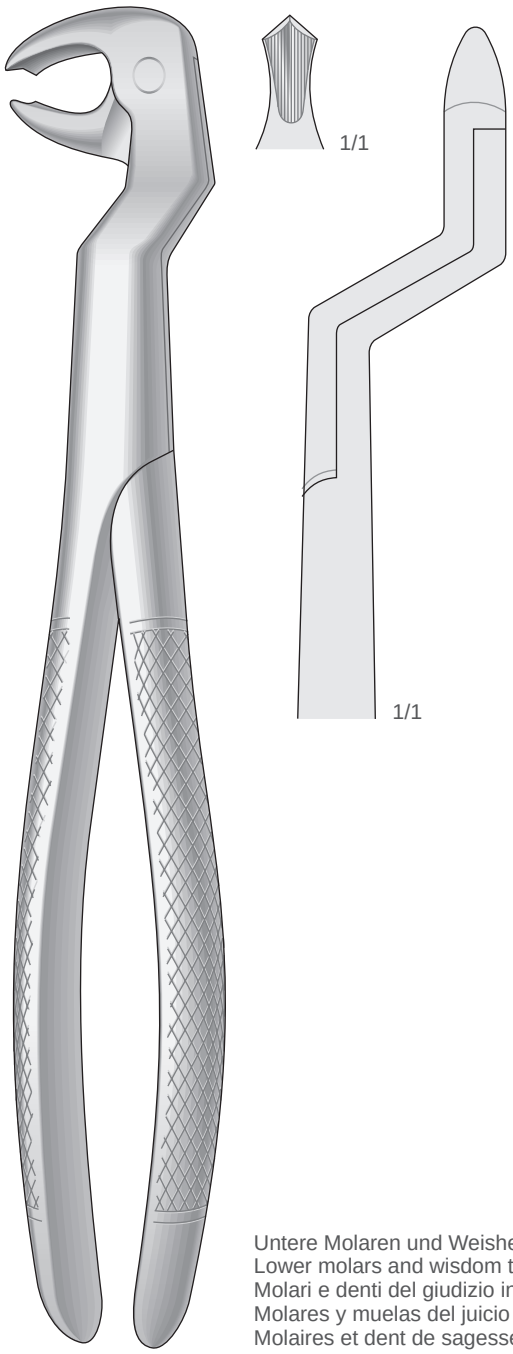
Zahnzangen, Englische Form
Extracting Forceps, English Pattern
Pinze per estrazione, Forma Inglese
Pinzas da extracción, Forma Inglesa
Daviers, Forme Anglaise



Untere Molaren und Weisheitzähne, rechts
Lower molars and wisdom teeths, right
Molari e denti del giudizio inferiori, a destra
Molares y muelas del juicio inferiores, derecha
Molaires et dent de sagesse inférieures, droites

ROUTURIER

13-170-22R

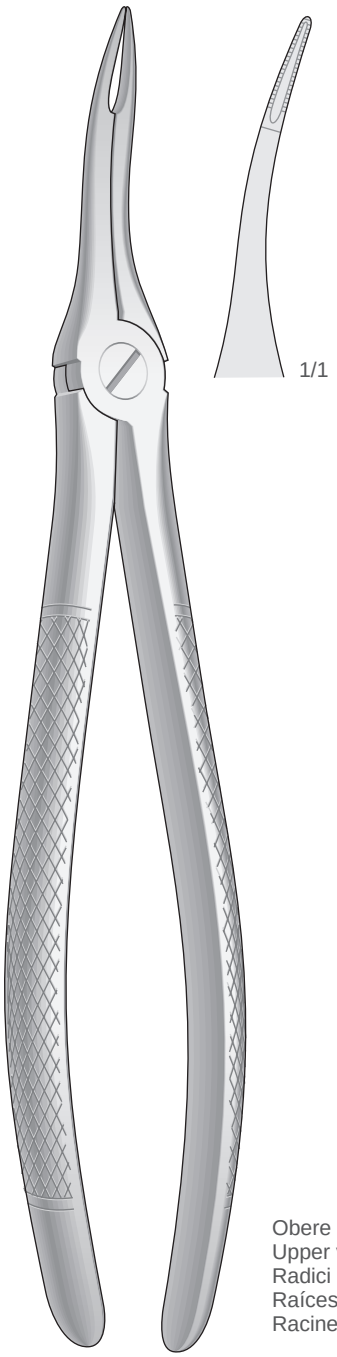


Untere Molaren und Weisheitzähne, links
Lower molars and wisdom teeths, left
Molari e denti del giudizio inferiori, a sinistra
Molares y muelas del juicio inferiores, izquierda
Molaires et dent de sagesse inférieures, gauches

ROUTURIER

13-170-22L

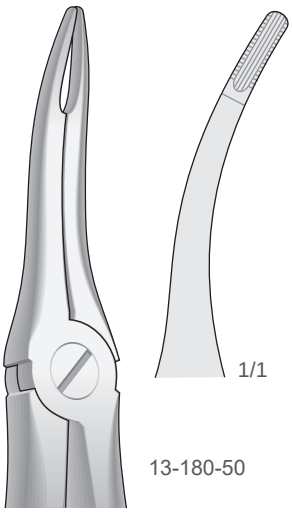
Zahnzangen, Englische Form
Extracting Forceps, English Pattern
Pinze per estrazione, Forma Inglese
Pinzas da extracción, Forma Inglesa
Daviers, Forme Anglaise



Obere Wurzeln sehr feine
Upper very fine roots
Radici superiori molto sottili
Raíces superiores muy finas
Racines supérieures très fines

Fig. 49

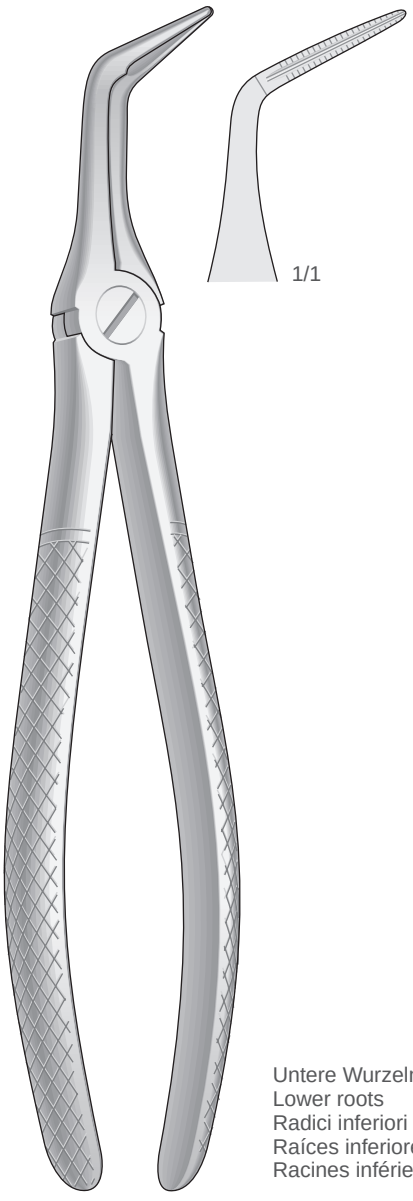
13-180-49



13-180-50

Fig. 48 - 44

Obere Wurzeln
Upper roots
Radici superiori
Raíces superiores
Racines supérieures



Untere Wurzeln
Lower roots
Radici inferiori
Raíces inferiores
Racines inférieures

Fig. 46L
13-190-46L

Zahnzangen, Paßformgriff
Extracting Forceps, Anatomical Handle
Pinze per estrazione, Manico anatomico
Pinzas da extracción, Mango anatómico
Daviers, Manche anatomique

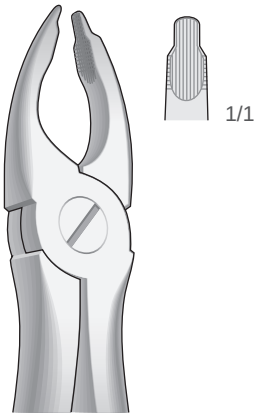


Fig. 34
13-200-34

Obere Schneide- und Eckzähne
Upper incisors and cuspids
Incisivi e canini superiori
Incisivos y caninos superiores
Incisives et canines supérieures

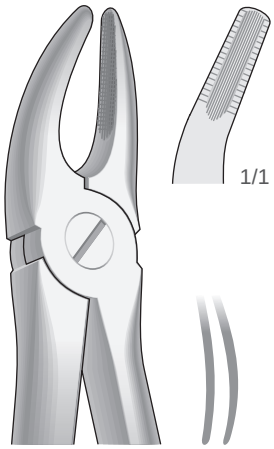


Fig. 7
13-200-7

Obere Prämolaren
Upper premolars
Premolari superiori
Premolares superiores
Prémolaires supérieures

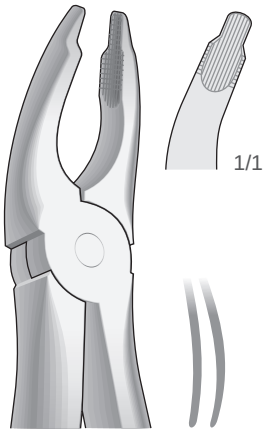


Fig. 35
13-200-35

Obere Schneidezähne und Prämolaren, tiefgreifend
Upper incisors and bicuspids, deep-gripping
Incisivi e premolari superiori, presa in profondità
Incisivos y premolares superiores, a gran calado
Incisives et prémolaires supérieures, à attaque profonde

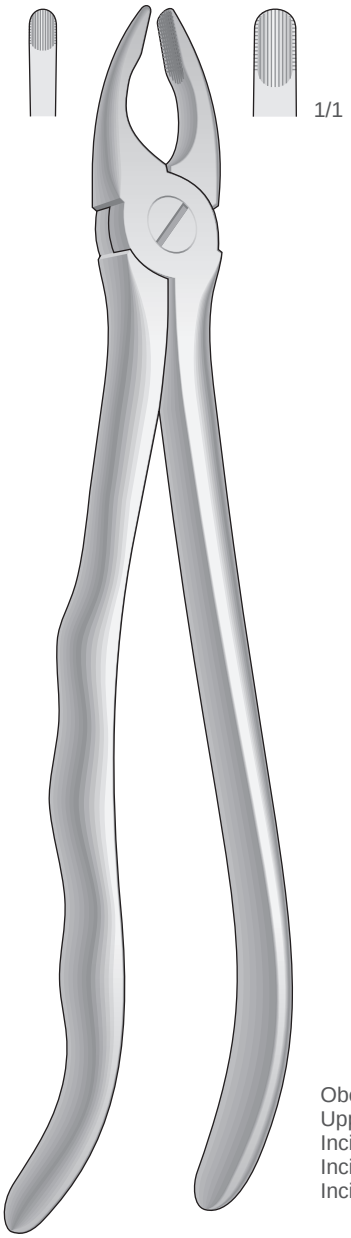
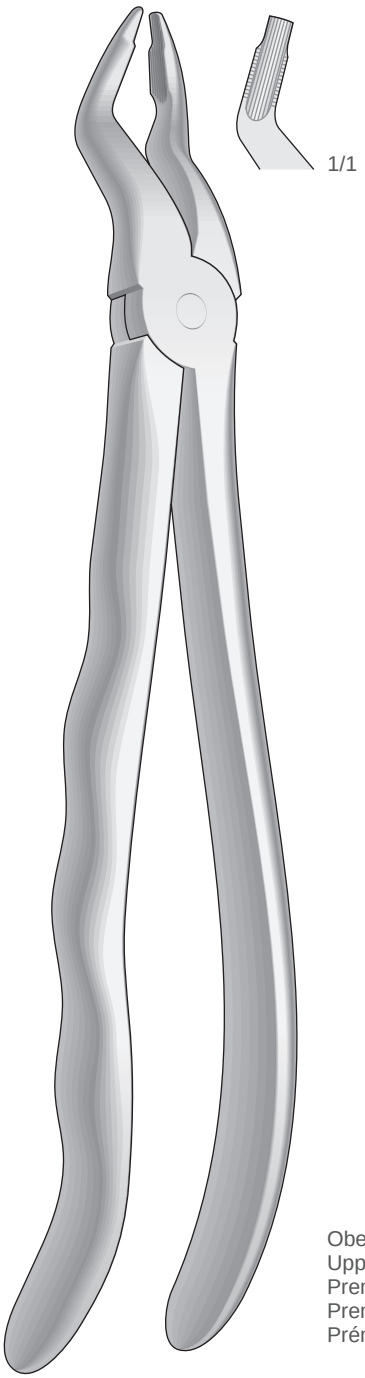


Fig. 3
13-200-3

Obere Schneide- und Eckzähne
Upper incisors and cuspids
Incisivi e canini superiori
Incisivos y caninos superiores
Incisives et canines supérieures

Zahnzangen, Paßformgriff
Extracting Forceps, Anatomical Handle
Pinze per estrazione, Manico anatomico
Pinzas da extracción, Mango anatómico
Daviers, Manche anatomique



Obere Prämolaren
Upper premolars
Premolari superiori
Premolares superiores
Prémolaires supérieures

Fig. 31
13-210-31

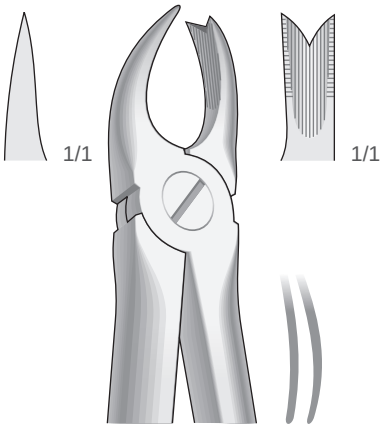


Fig. 66R (89)
13-210-66R

Obere Molaren, rechts Upper molars, right
Molari superiori, destra
Molares superiores, derechos
Molaires supérieures, droites

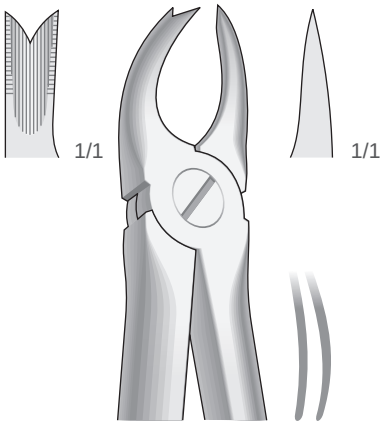


Fig. 66L (90)
13-210-66L

Obere Molaren, links
Upper molars, left
Molari superiori, sinistra
Molares superiores, izquierdos
Molaires supérieures, gauches

Zahnzangen, Paßformgriff
Extracting Forceps, Anatomical Handle
Pinze per estrazione, Manico anatomico
Pinzas da extracción, Mango anatómico
Daviers, Manche anatomique

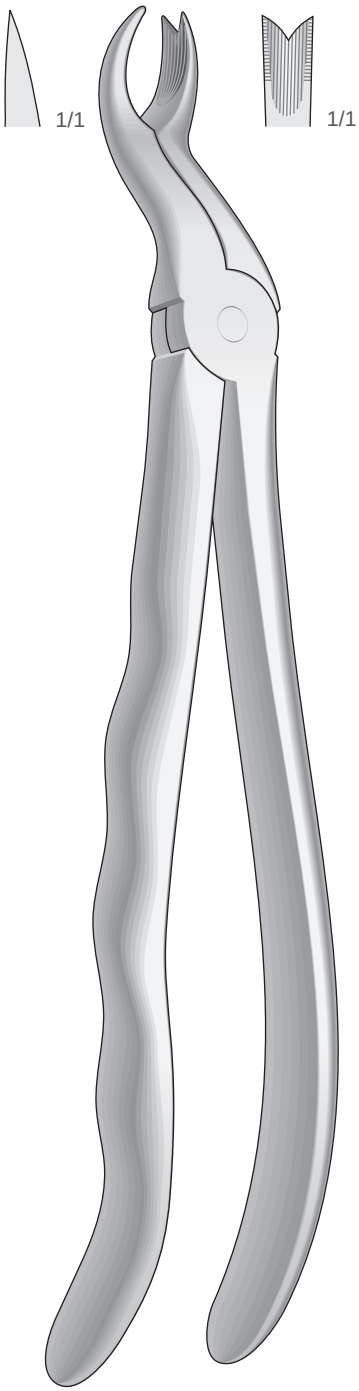


Fig. 67R
13-220-67R

Obere Molaren, rechts
Upper molars, right
Molari superiori, destra
Molares superiores, derechos
Molaires supérieures, droites

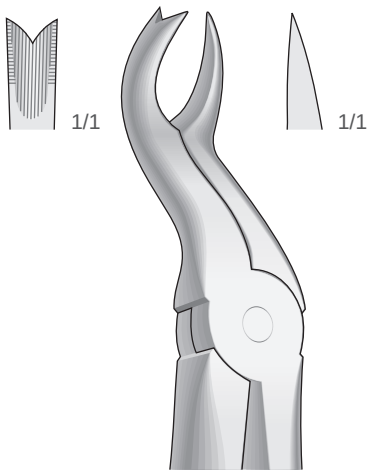


Fig. 67L
13-220-67L

Obere Molaren, links
Upper molars, left
Molari superiori, sinistra
Molares superiores, izquierdos
Molaires supérieures, gauches

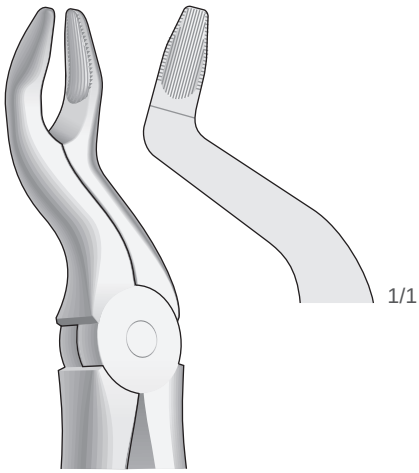


Fig. 67N
13-220-67N

Obere Molaren
Upper molars Molari
superiori Molares
superiores Molaires
supérieures

Zahnzangen, Paßformgriff
Extracting Forceps, Anatomical Handle
Pinze per estrazione, Manico anatomico
Pinzas da extracción, Mango anatómico
Daviers, Manche anatomique

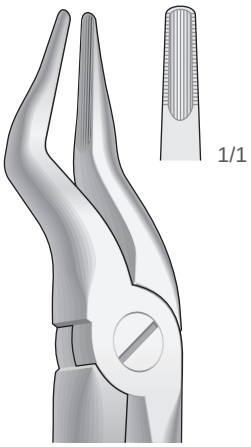
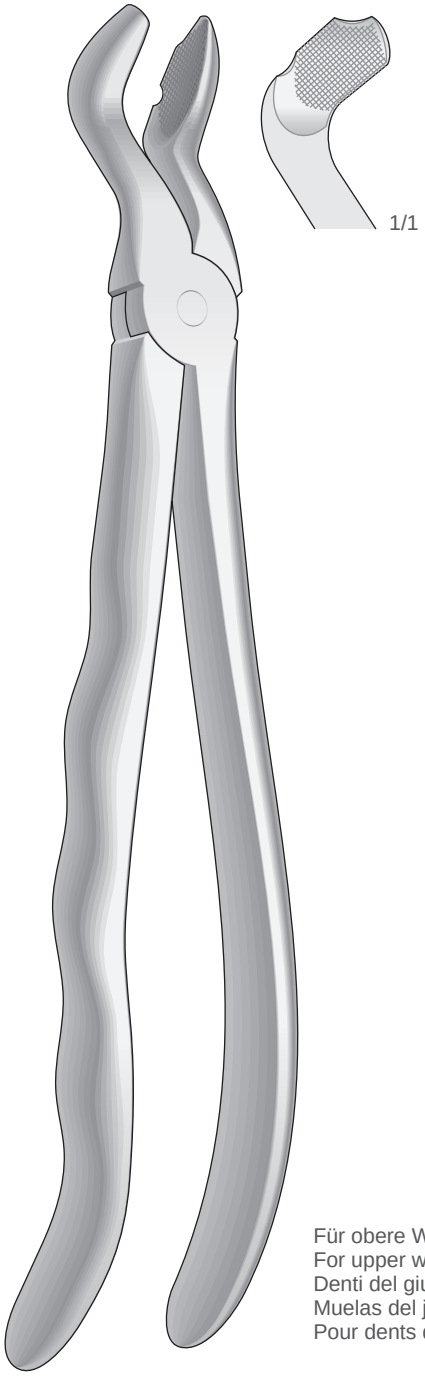


Fig. 51B
13-230-51B



FELSCH
Fig. 80
13-230-80

Obere Dritte Molaren Upper molars Ottavi superiori Molares superiores Molaires supérieures

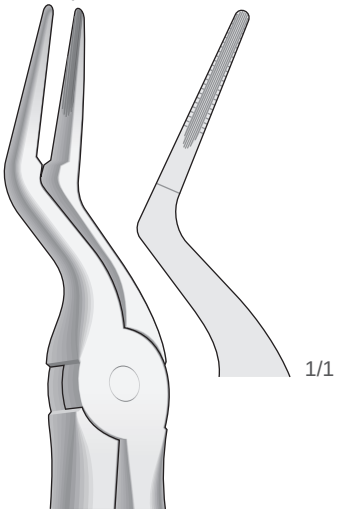


Fig. 97
13-230-97

Obere Wurzelplitterzange
Upper Root Fragments Frammenti e radici superiori Fragmentos de raíces superiores Fragments des racines supérieures

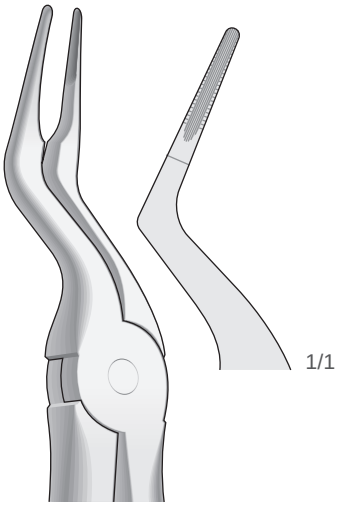


Fig. 97B
13-230-97B

Obere Wurzelplitterzange
Upper Root Fragments Frammenti e radici superiori Fragmentos de raíces superiores Fragments des racines supérieures

Für obere Weisheitszähne, mit Fangvorrichtung
For upper wisdom teeth, with retaining device
Denti del giudizio superiori, con dispositivo di presa
Muelas del juicio superiores, con dìspositivo de retencìon
Pour dents de sagesse supérieures, mors conçus pour recueillir la dent

Zahnzangen, Paßformgriff
Extracting Forceps, Anatomical Handle
Pinze per estrazione, Manico anatomico
Pinzas da extracción, Mango anatómico
Daviers, Manche anatomique

Obere Wurzeln sehr feine
Upper very fine roots
Radici superiori molto sottili
Raíces superiores muy finas
Racines supérieures très fines

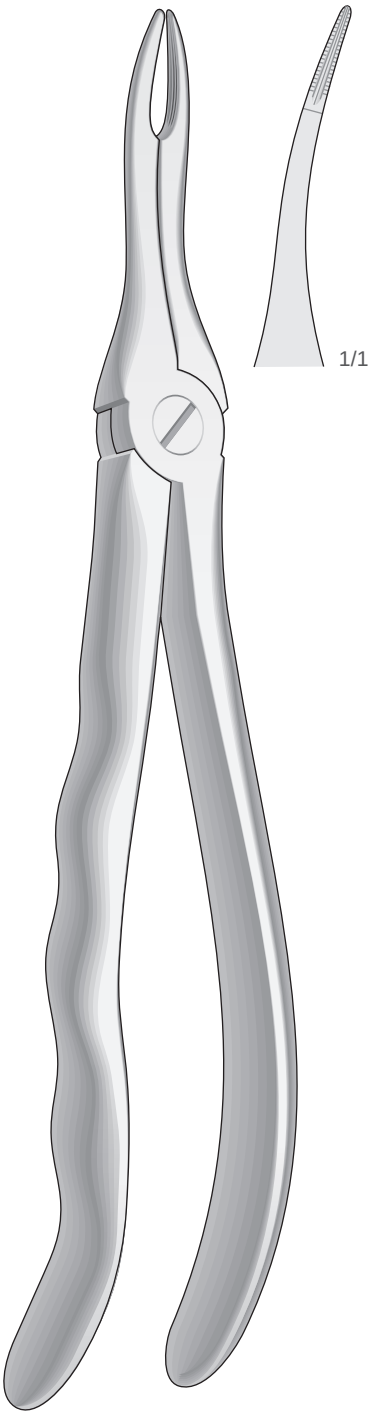


Fig. 49
13-240-49

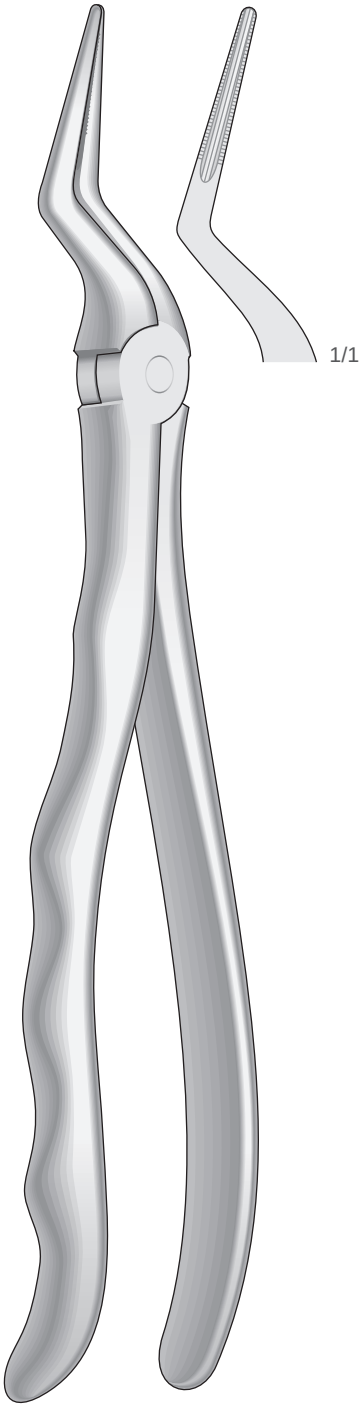


Fig. 51LX
13-240-51LX

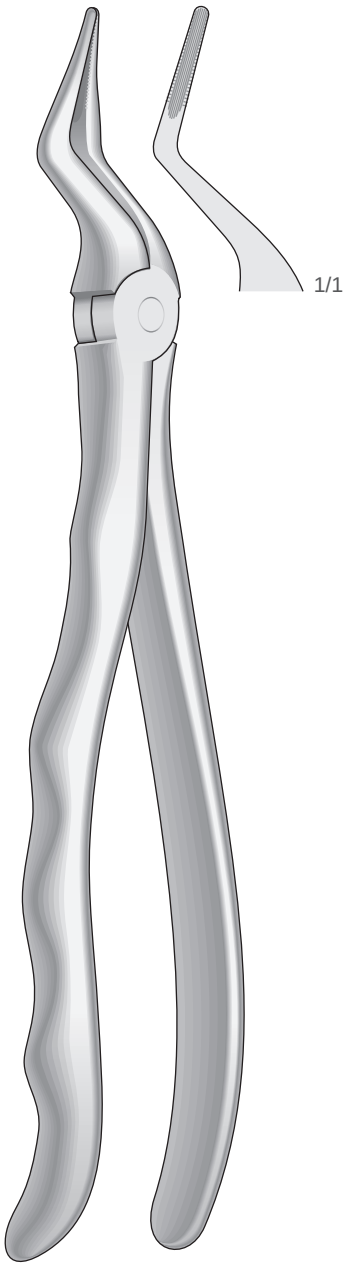


Fig. 351S
13-240-351S

Zahnzangen, Paßformgriff
Extracting Forceps, Anatomical Handle
Pinze per estrazione, Manico anatomico
Pinzas da extracción, Mango anatómico
Daviers, Manche anatomique

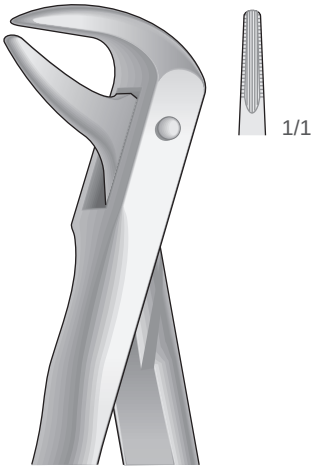
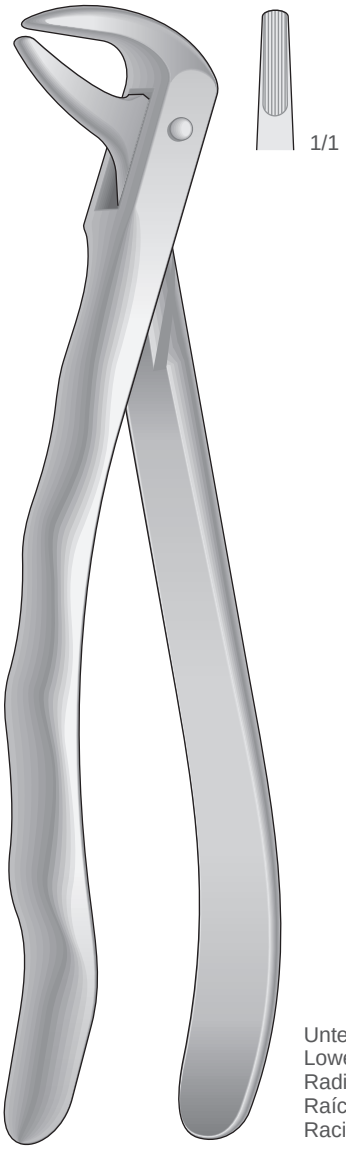


Fig. 74N
13-250-74N

Untere Wurzeln Schneide- und Eckzähne Lower roots, incisors and cuspids Radici, incisivi e canini inferiori Raíces, incisivos y caninos inferiores Racines, incisives et canines inférieures



Untere Wurzeln Schneide- und Eckzähne
Lower roots, incisors and cuspids
Radici, incisivi e canini inferiori
Raíces, incisivos y caninos inferiores
Racines, incisives et canines inférieures

Fig. 74
13-250-74

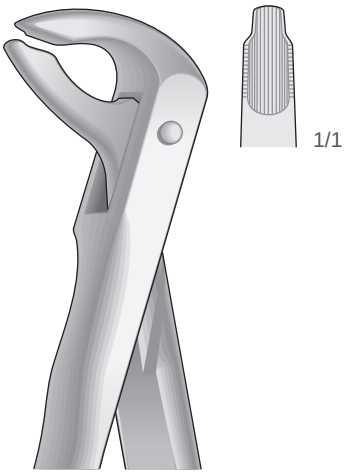


Fig. 36
13-250-36

Untere Wurzeln Schneide- und Eckzähne Lower roots, incisors and cuspids Radici, incisivi e canini inferiori Raíces, incisivos y caninos inferiores Racines, incisives et canines inférieures

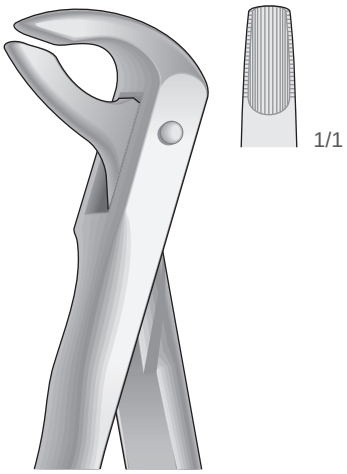


Fig. 36N
13-250-36N

Untere Wurzeln Schneide- und Eckzähne Lower roots, incisors and cuspids Radici, incisivi e canini inferiori Raíces, incisivos y caninos inferiores Racines, incisives et canines inférieures

Zahnzangen, Paßformgriff
Extracting Forceps, Anatomical Handle
Pinze per estrazione, Manico anatomico
Pinzas da extracción, Mango anatómico
Daviers, Manche anatomique

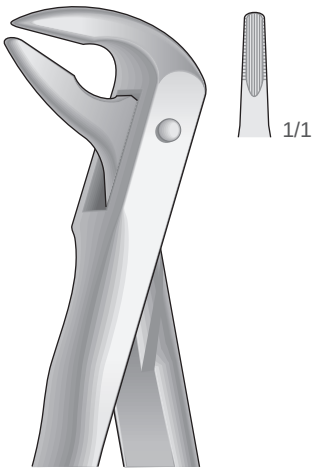


Fig. 59
13-260-59

Untere Wurzelplitterzange
Lower Root Fragments
Frammenti e radici inferiori
Fragmentos de raíces inferiores
Fragments des racines inférieures

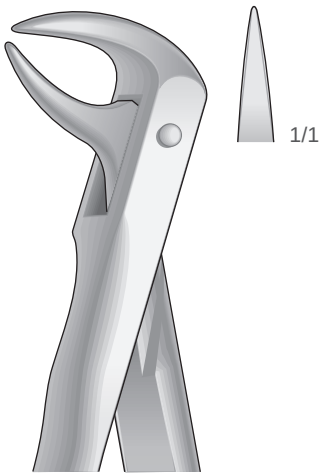


Fig. 86C
13-260-86C

Untere Molaren mit kariösen oder abgebrochenen Kronen Lower molars with carious or broken caps
Molari inferiori con corone cariate o spezzate
Molares inferiores con coronas rotas o cariadas Molaires inférieures avec couronnes cariées ou cassées

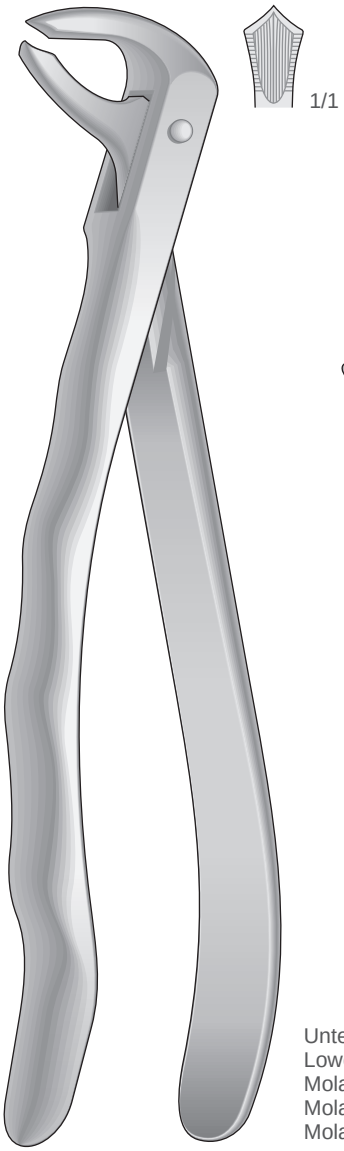


Fig. 73
13-260-73

Untere Molaren
Lower molars
Molari inferiori
Molares inferiores
Molaires inférieures



Fig. 13
13-260-13

Untere Prämolaren und Eckzähne
Lower premolars and cuspids
Canini e premolari inferiori
Caninos y premolares inferiores
Canines et prémolaires inférieures



Fig. 22
13-260-22

Untere Molaren
Lower molars
Molari inferiori
Molares inferiores
Molaires inférieures

Zahnzangen, Paßformgriff
Extracting Forceps, Anatomical Handle
Pinze per estrazione, Manico anatomico
Pinzas da extracción, Mango anatómico
Daviers, Manche anatomique

Untere Weisheitszähne
Lower wisdom teeths
Denti del giudizio inferiori
Muelas del juicio inferiores
Dent de sagesse inférieures

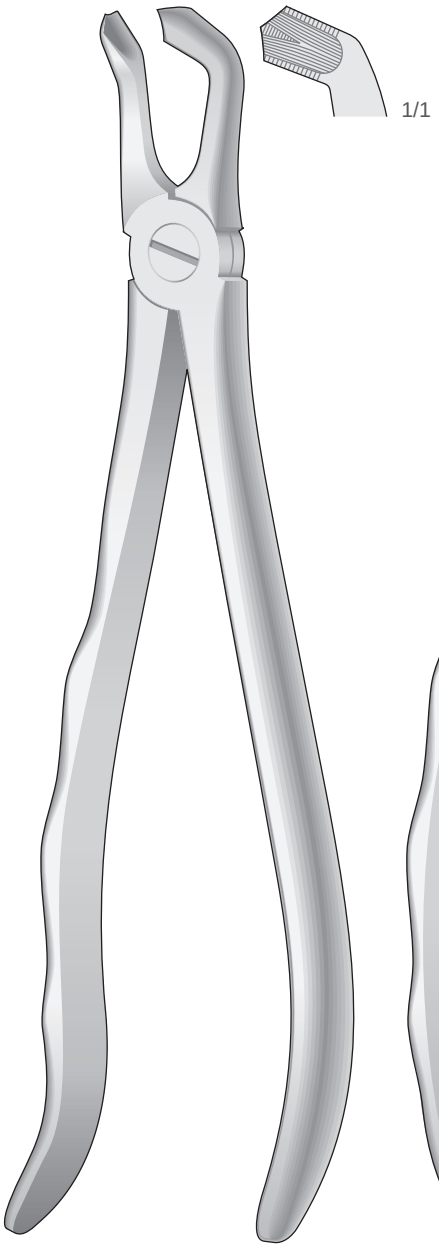


Fig. 79
13-270-79

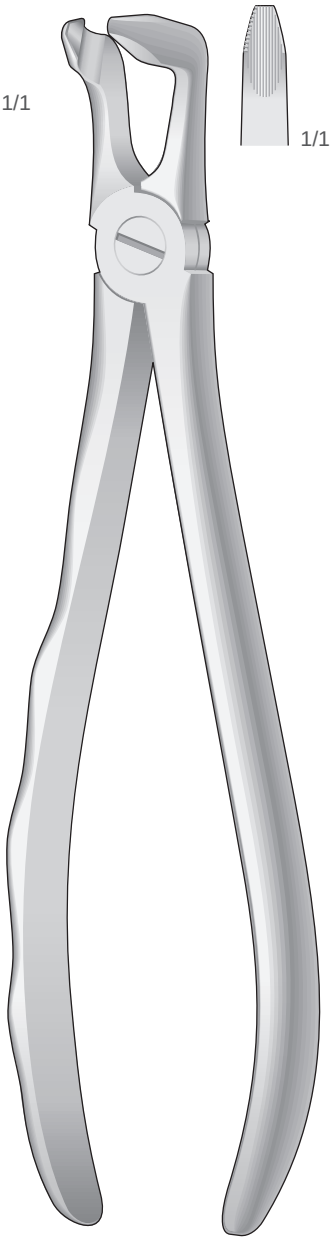


Fig. 79N
13-280-79N

Untere Prämolaren
Lower premolars
Premolari inferiori
Premolares inferiores
Prémolaires inférieures

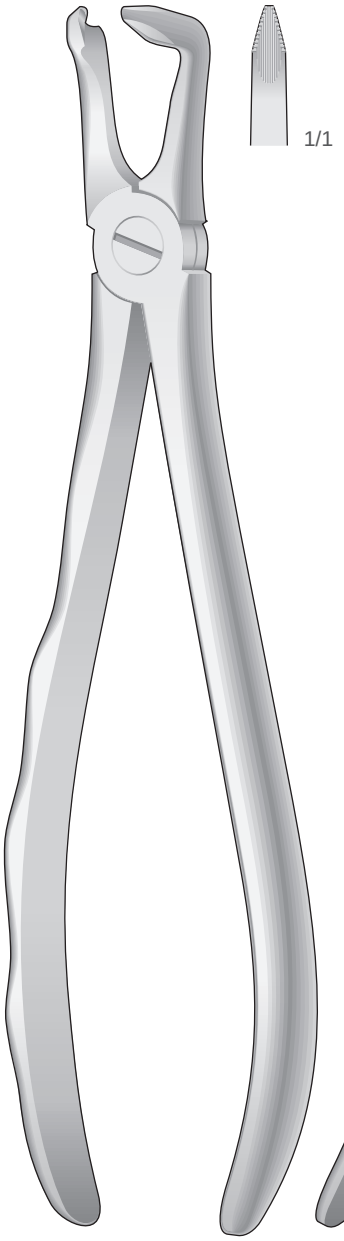


Fig. 46N
13-290-46N

Untere Molaren
Lower Molars
Molari inferiori
Molares inferiores
Molaires inférieures

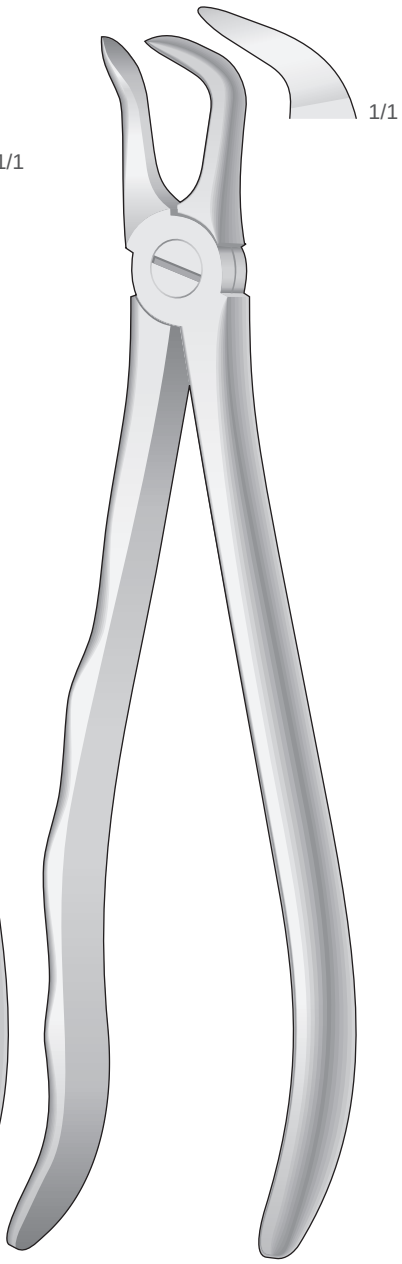


Fig. 87
13-300-87

Zahnzangen, Paßformgriff
Extracting Forceps, Anatomical Handle
Pinze per estrazione, Manico anatomico
Pinzas da extracción, Mango anatómico
Daviers, Manche anatomique



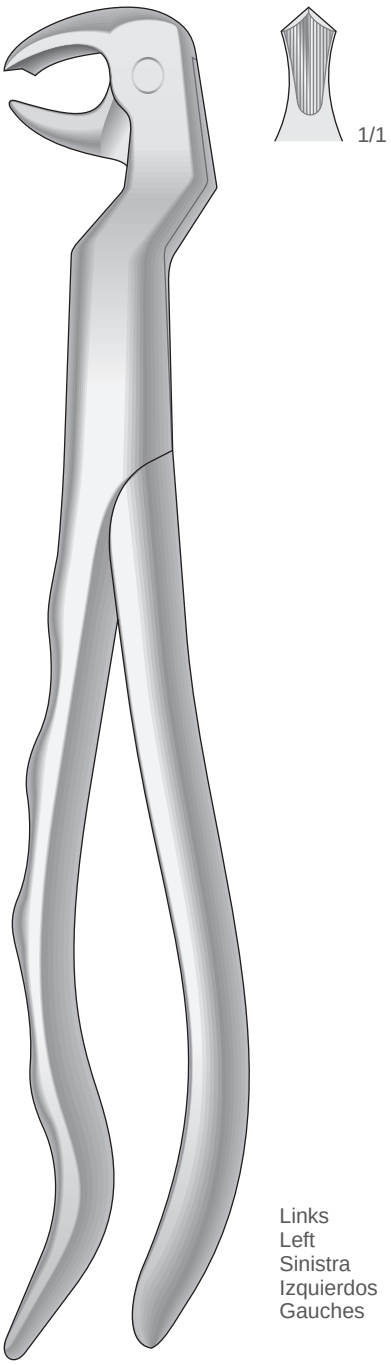
Fig. 46LX
13-310-46LX



Fig. 46L
13-310-46L

Zahnzangen, Paßformgriff
Extracting Forceps, Anatomical Handle
Pinze per estrazione, Manico anatomico
Pinzas da extracción, Mango anatómico
Daviers, Manche anatomique

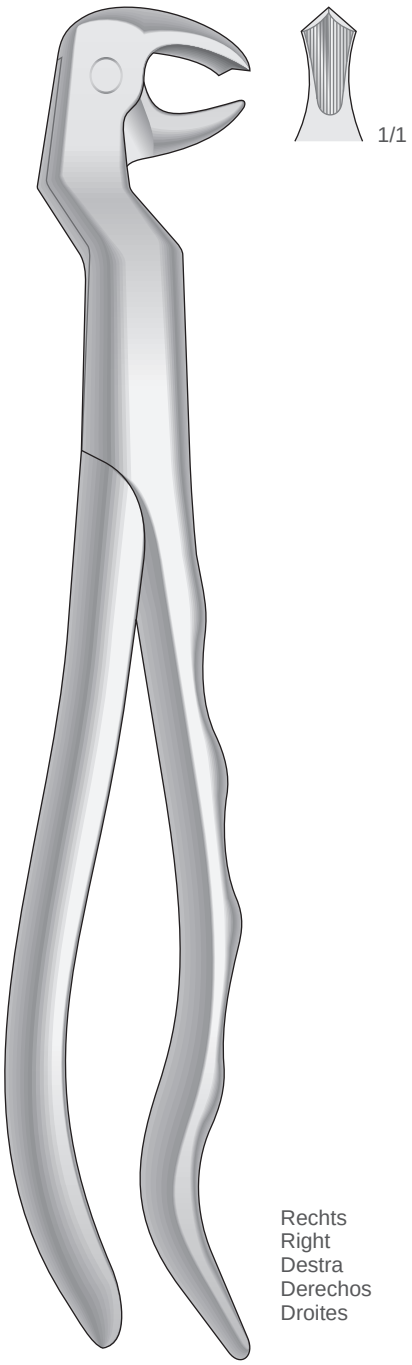
Untere Molaren und Weisheitzähne
Lower molars and wisdom teeths
Molari e denti del giudizio inferiori
Molares y muelas del juicio inferiores
Molaires et dent de sagesse inférieures



1/1

Links
Left
Sinistra
Izquierdos
Gauches

13-320-22L



1/1

Rechts
Right
Destra
Derechos
Droites

13-320-22R

Zahnzangen, Paßformgriff
Extracting Forceps, Anatomical Handle
Pinze per estrazione, Manico anatomico
Pinzas da extracción, Mango anatómico
Daviers, Manche anatomique

Untere Wurzeln sehr feine
Lower very fine roots
Radici inferiori molto sottili
Raíces inferiores muy finas
Racines inférieures très fines

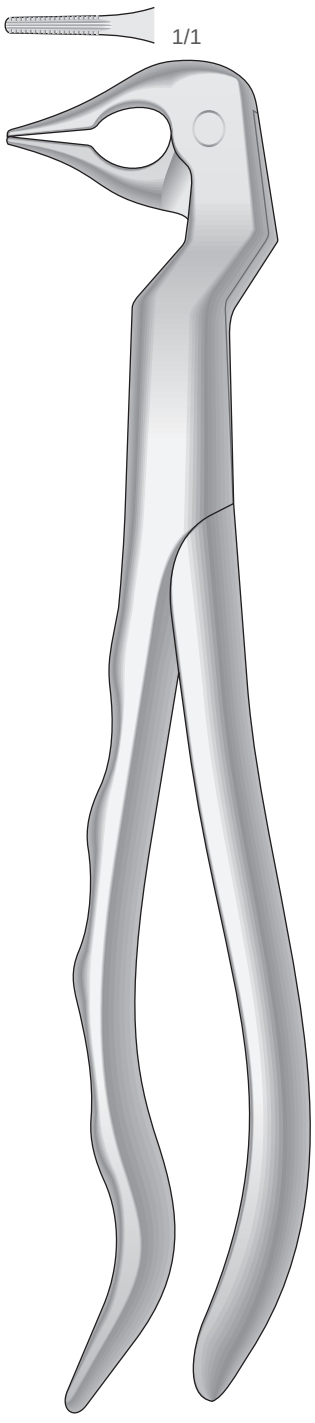


Fig.133
13-330-133L

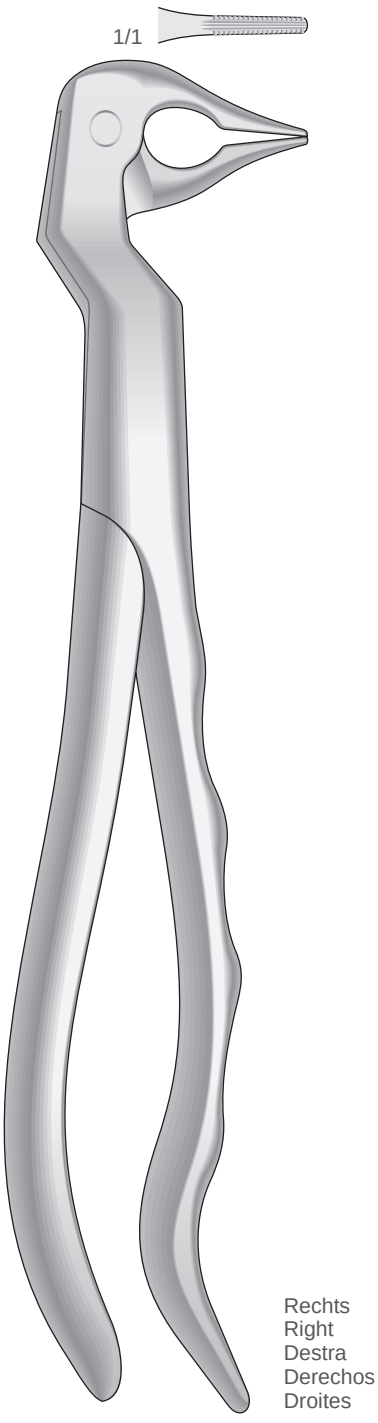


Fig.133
13-330-133R

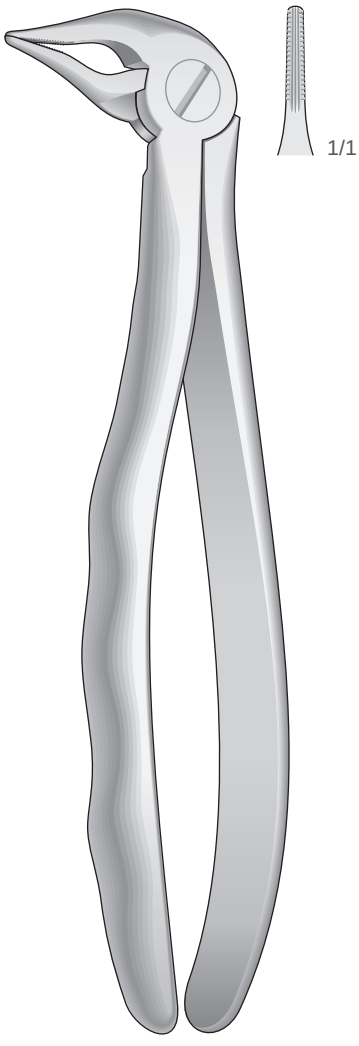


Fig.333S
13-340-333S

Zahnzangen, Amerikanische Form
Extracting Forceps, American Pattern
Pinze per estrazione, Forma Americana
Pinzas da extracción, Forma Americana
Daviers, Forme Américaine

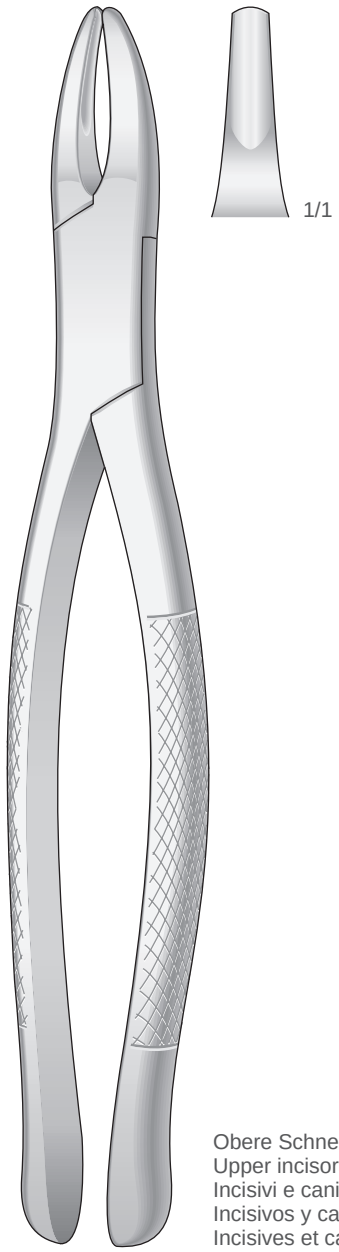
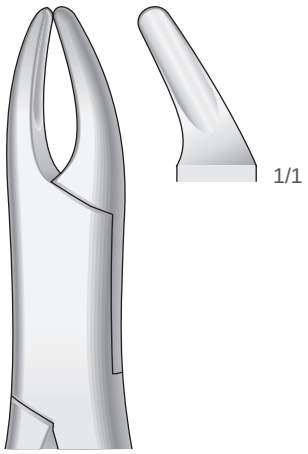


Fig. 1
13-350-1

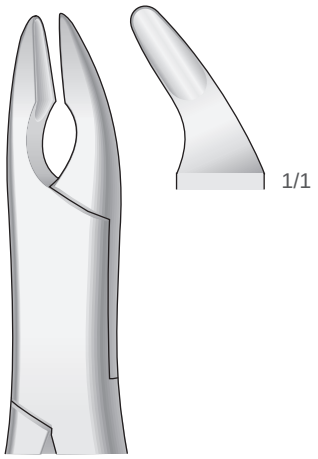
Obere Schneide- und Eckzähne
Upper incisors and cuspids
Incisivi e canini superiori
Incisivos y caninos superiores
Incisives et canines supérieures



CRYER

Fig. 150
13-350-150

Obere Prämolaren, Schneidezähne, Wurzeln
Upper Bicuspids, incisors and roots
Premolari, incisivi e radici superiori
Premolares, incisivos y raíces superiores
Prémolaires, incisives et racines supérieures



CRYER

Fig. 150A
13-350-150A

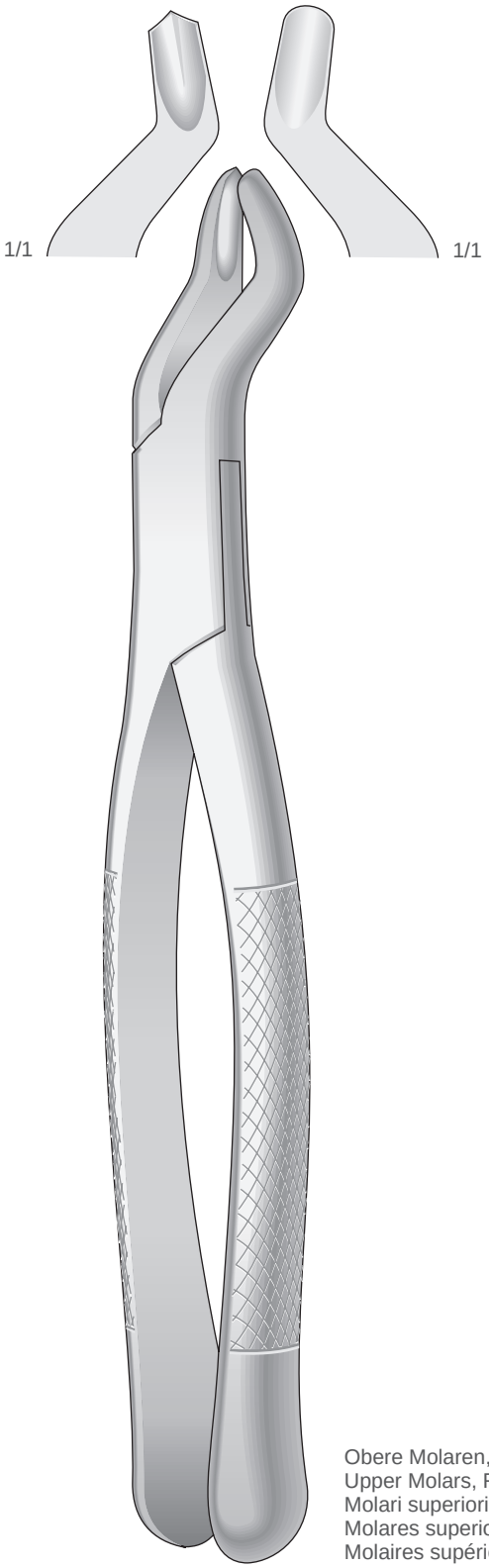
Obere Prämolaren, Schneidezähne, Wurzeln
Upper Bicuspids, incisors and roots
Premolari, incisivi e radici superiori
Premolares, incisivos y raíces superiores
Prémolaires, incisives et racines supérieures



Fig. 62
13-350-62

Schneidezähne, Prämolaren, Milchzähne
Incisors, premolars, deciduous teeth
Incisivi, premolari, denti da latte Incisivos, premolares, dientes de leche Incisives, prémolaires, dents de lait

Zahnzangen, Amerikanische Form
Extracting Forceps, American Pattern
Pinze per estrazione, Forma Americana
Pinzas da extracción, Forma Americana
Daviers, Forme Américaine



Obere Molaren, Rechts
Upper Molars, Right
Molari superiori, Destra
Molares superiores, Derechos
Molaires supérieures, Droites

Fig. 53R
13-360-53R

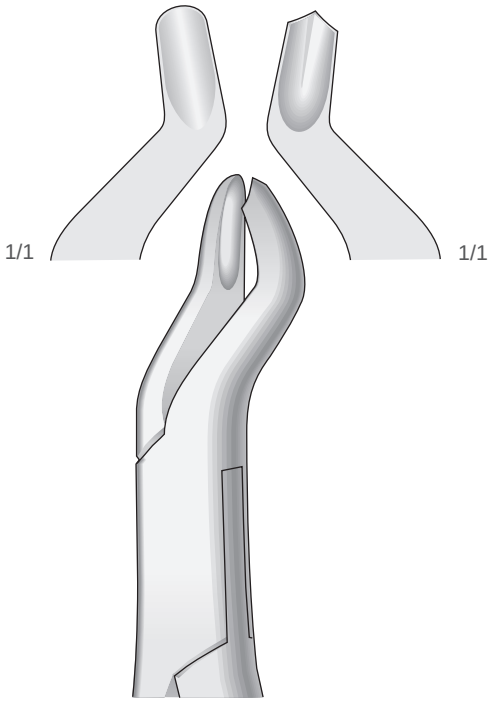
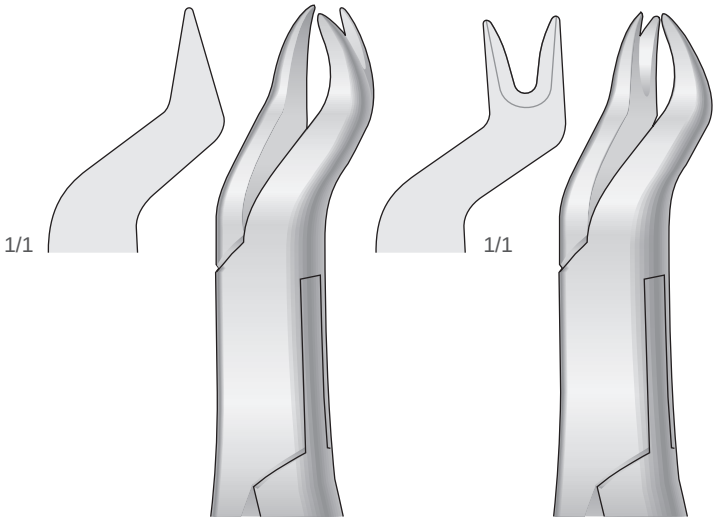


Fig. 53L
13-360-53L

Obere Molaren, Links
Upper Molars, Left
Molari superiori, Sinistra
Molares superiores, Izquierdos
Molaires supérieures, Gauches



NEVIUS

Fig. 88R
13-360-88R

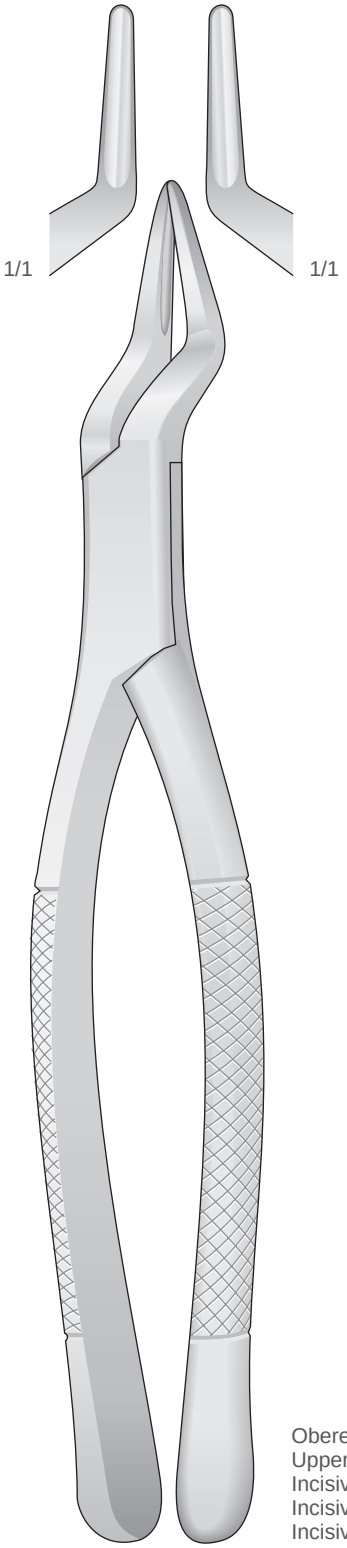
Obere Molaren, Rechts Upper Molars, Right
Molari superiori, Destra
Molares superiores, Derechos
Molaires supérieures, Droites

NEVIUS

Fig. 88L
13-360-88L

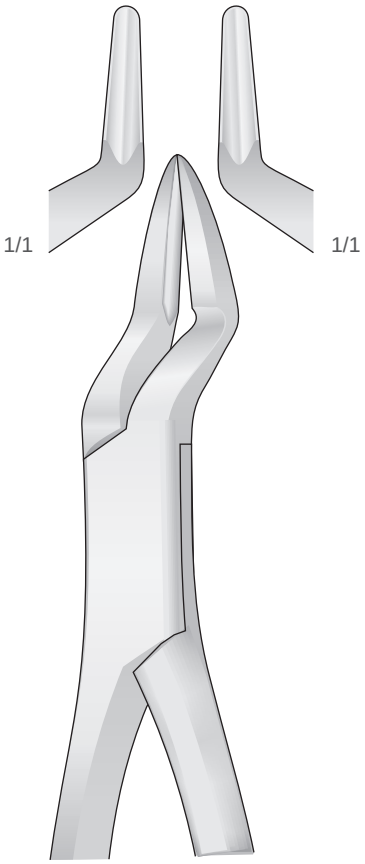
Obere Molaren, Links
Upper Molars, Left
Molari superiori, Sinistra
Molares superiores, Izquierdos
Molaires supérieures, Gauches

Zahnzangen, Amerikanische Form
Extracting Forceps, American Pattern
Pinze per estrazione, Forma Americana
Pinzas da extracción, Forma Americana
Daviers, Forme Américaine



Obere Schneidezähne und Wurlzeln
Upper Incisors and Roots
Incisivi e radici superiori
Incisivos y raices superiores
Incisives et racines supérieures

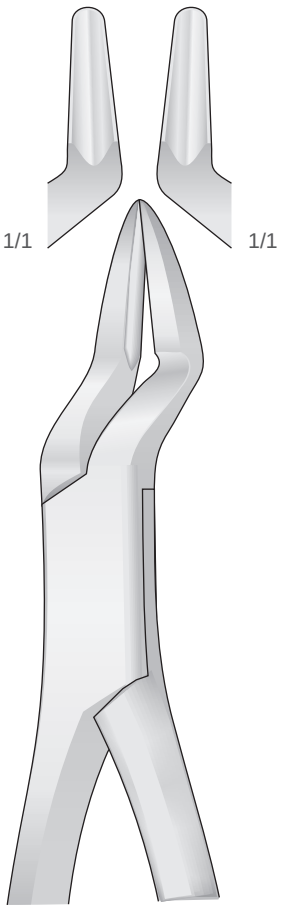
Fig.65
13-370-65



PARMLY

Fig. 32A
13-370-32A

Obere Wurzeln und Prämolaren
Upper Roots and Premolars Radici
e premolari superiori Raices y
premolares superiores Racines et
prémolaires supérieures


PARMLY

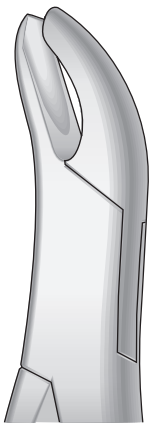
Fig. 32
13-370-32

Obere Prämolaren und Molaren
Upper Premolars and Molars
Premolari e molari superiori
Premolares y Molares superiores
Prémolaires et Molaires supérieures

Zahnzangen, Amerikanische Form
Extracting Forceps, American Pattern
Pinze per estrazione, Forma Americana
Pinzas da extracción, Forma Americana
Daviers, Forme Américaine



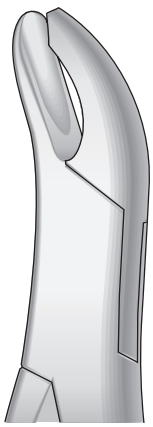




HARRIS

Fig. 18R
13-380-18R

Obere Molaren, Rechts Upper Molars, Right
Molari superiori, Destra
Molares superiores, Derechos
Molaires supérieures, Droites

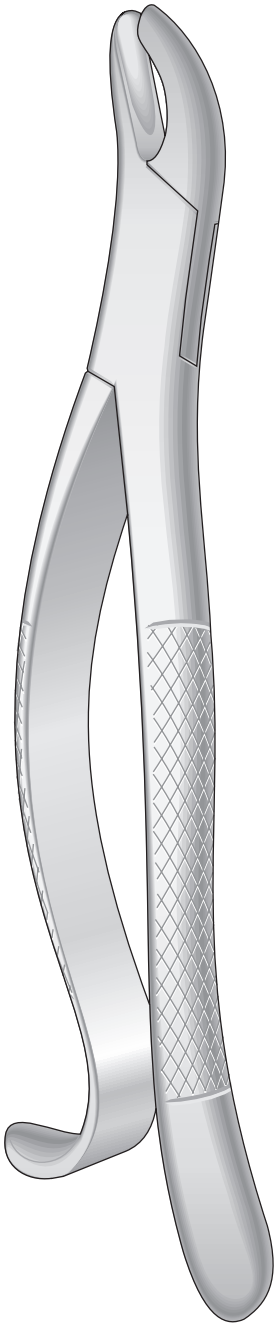


HARRIS

Fig. 18L
13-380-18L

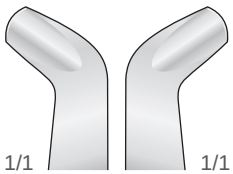
Obere Molaren, Links
Upper Molars, Left
Molari superiori, Sinistra
Molares superiores, Isquierdos
Molaires supérieures, Gauches





Obere Molaren
Upper Molars
Molari superiori
Molares superiores
Molaires supérieures

Fig. 24
13-380-24



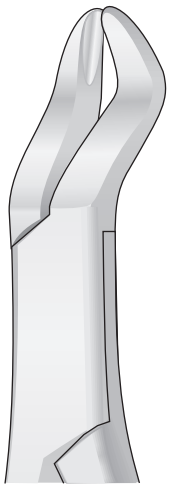
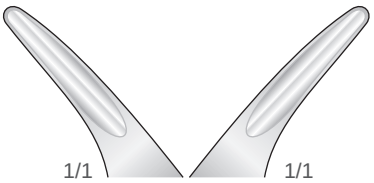
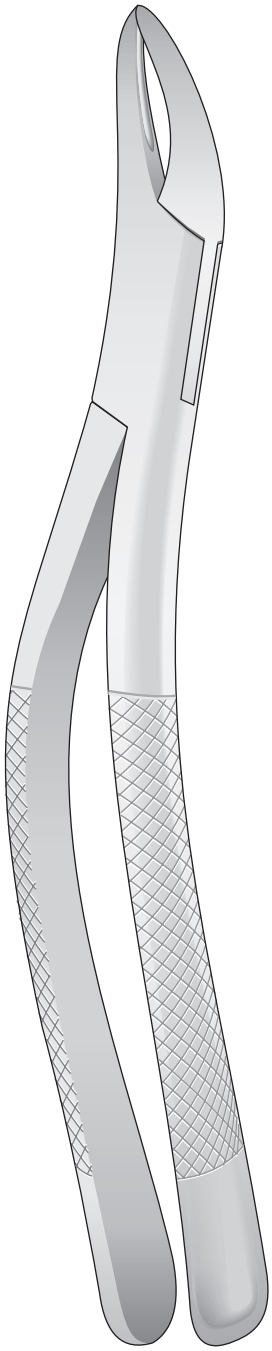


Fig. 210
13-380-210

Obere Molaren
Upper Molars Molari superiori Molares superiores Molaires supérieures

Zahnzangen, Amerikanische Form
Extracting Forceps, American Pattern
Pinze per estrazione, Forma Americana
Pinzas da extracción, Forma Americana
Daviers, Forme Américaine





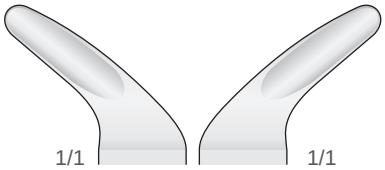
Obere und Untere
Upper and lower
Superiori e inferiori
Superiores y inferiores
Supérieures et inférieures

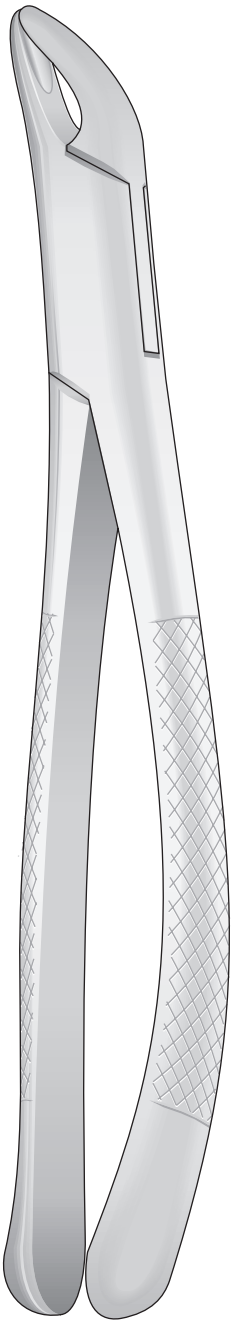
Wurzeln
Roots
Radici
Raices
Racines

TOMES

Fig.69

13-390-69





Untere
Lower
Inferiori
Inferiores
Inférieures

Schneidezähne, Prämolaren, Wurzeln
Incisors, Premolars, Roots
Incisivi, premolari, radici
Incisivos, premolares, raices
Incisives, prémolaires, racines

CRYER

Fig.151

13-400-151



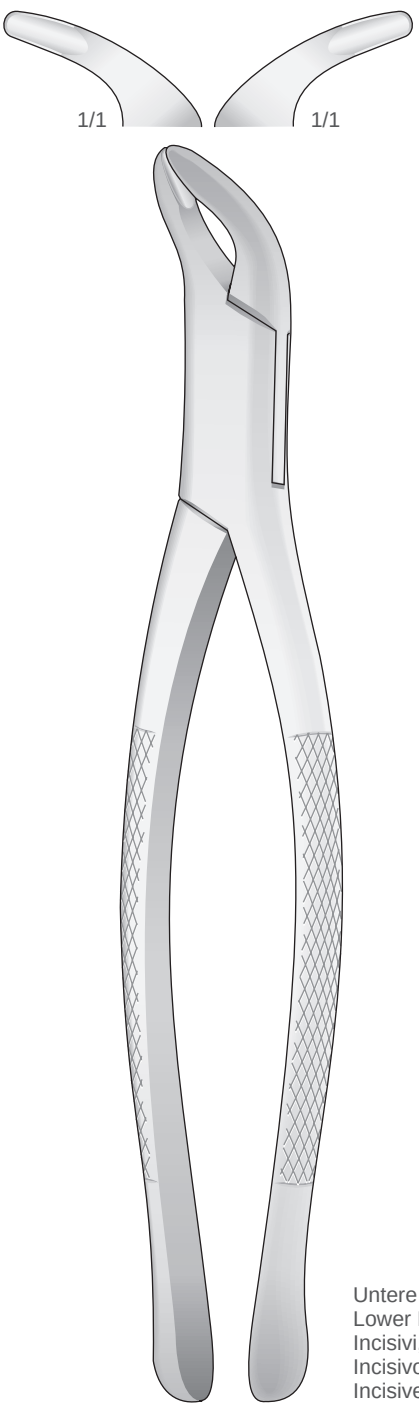


HULL

Fig. 101
13-410-101

Für Eckzähne und Prämolaren,
Universalzange und Kinderzange
For canines and Premolars,
Universal and Tooth forceps for children
Canini e premolari,
universale e per bambini
Caninos y premolares,
universal y para niños
Canines et prémolaires,
universel et pour enfants

Zahnzangen, Amerikanische Form
Extracting Forceps, American Pattern
Pinze per estrazione, Forma Americana
Pinzas da extracción, Forma Americana
Daviers, Forme Américaine



Untere Schneidezähne, Prämolaren, Wurzeln
Lower Incisors, Premolars, Roots
Incisivi, premolari, radici inferiori
Incisivos, premolares, raices inferiores
Incisives, prémolaires, racines inférieures

Fig. 203
13-420-203

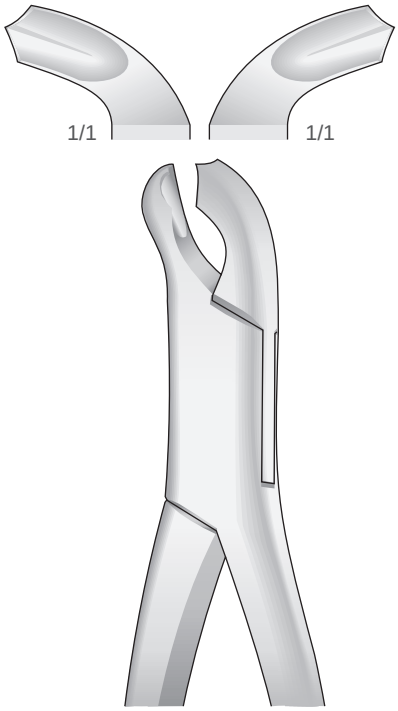


Fig. 17
13-420-17

Untere Molaren
Lower Molars
Molari inferiori
Molares inferiores
Molaires infèrieures

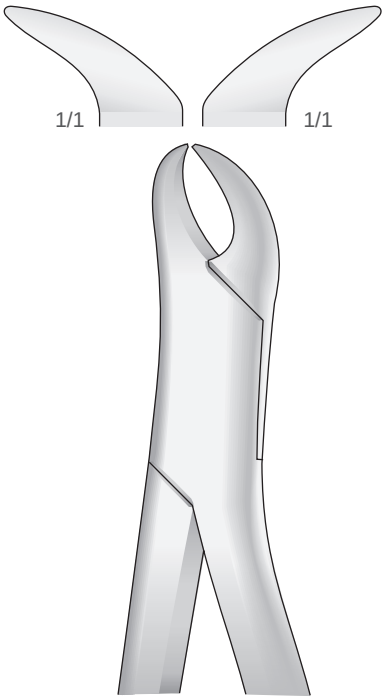
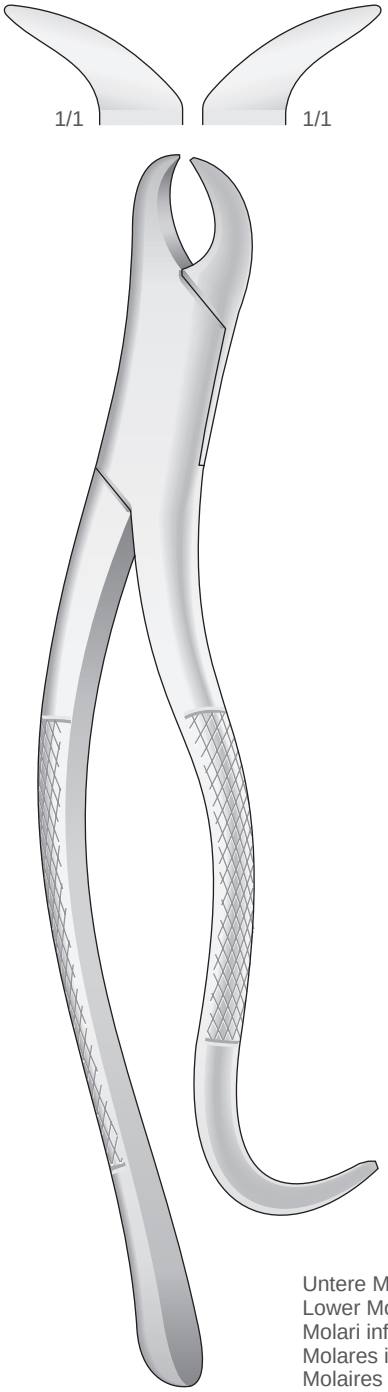


Fig. 23
13-420-23

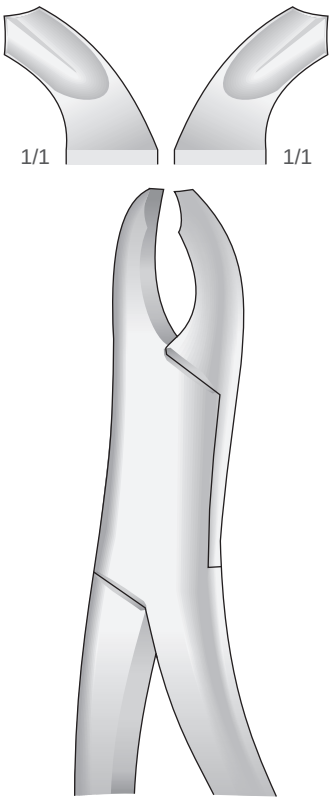
Untere Molaren
Lower Molars
Molari inferiori
Molares inferiores
Molaires infèrieures

Zahnzangen, Amerikanische Form
Extracting Forceps, American Pattern
Pinze per estrazione, Forma Americana
Pinzas da extracción, Forma Americana
Daviers, Forme Américaine



Untere Molaren
Lower Molars
Molari inferiori
Molares inferiores
Molaires inférieures

Fig. 16
13-430-16



HARRIS

Fig. 15
13-430-15

Untere Molaren
Lower Molars
Molari inferiori
Molares inferiores
Molaires infèrieures

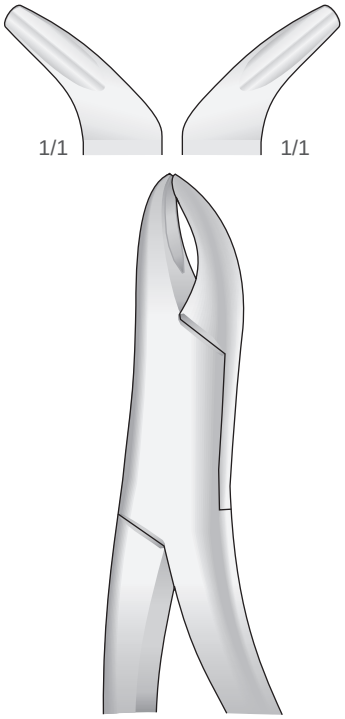
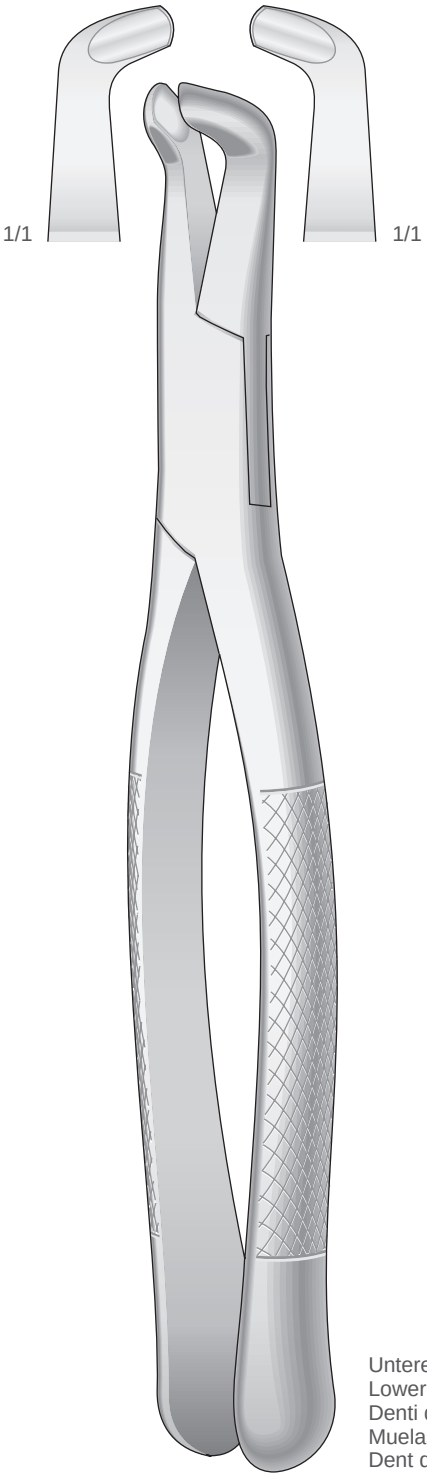


Fig. 103
13-430-103

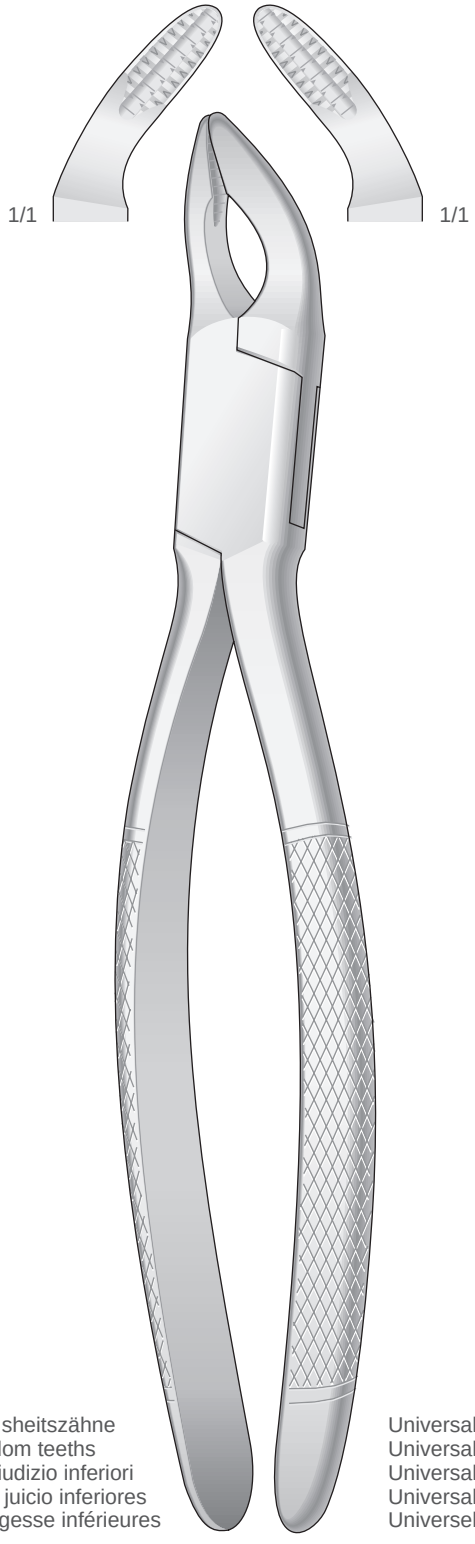
Untere Schneidezähne, Prämolaren, Wurzeln
Lower Incisors, Premolars, Roots
Incisivi, premolari, radici inferiori
Incisivos, premolares, raices inferiores
Incisives, prémolaires, racines inférieures

Zahnzangen, Amerikanische Form
Extracting Forceps, American Pattern
Pinze per estrazione, Forma Americana
Pinzas da extracción, Forma Americana
Daviers, Forme Américaine



Untere Weisheitszähne
Lower wisdom teeths
Denti del giudizio inferiori
Muelas del juicio inferiores
Dent de sagesse inférieures

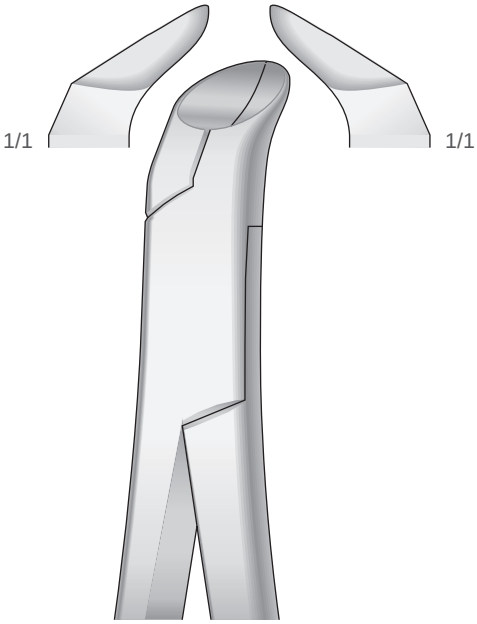
Fig. 222
13-440-222



Universal
Universal
Universale
Universal
Universel

COHEN

13-450-250

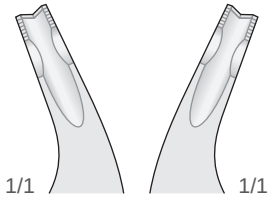


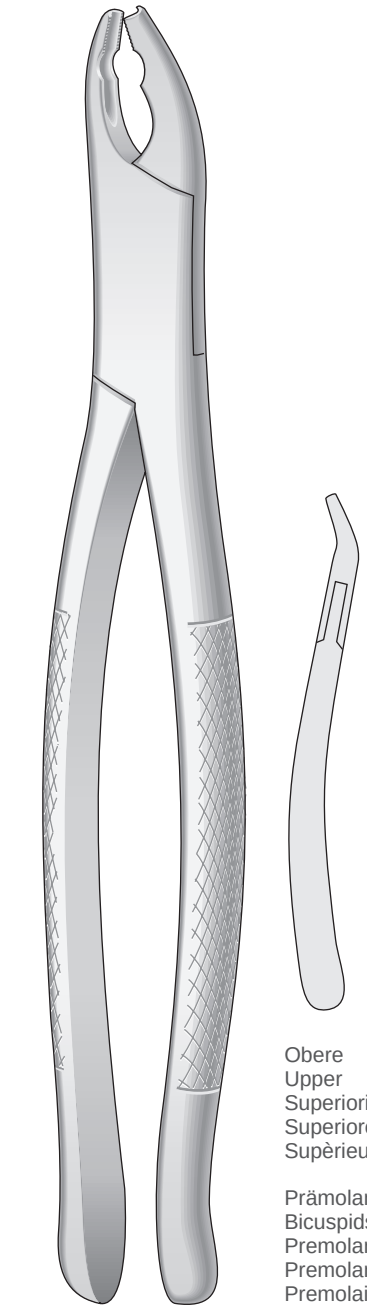
PHYSICK

Fig. 5
13-460-5

Untere Weisheitszähne
Lower wisdom teeths Denti
del giudizio inferiori Muelas
del juicio inferiores Dent de
sagesse inférieures

Zahnzangen, Amerikanische Form
Extracting Forceps, American Pattern
Pinze per estrazione, Forma Americana
Pinzas da extracción, Forma Americana
Daviers, Forme Américaine

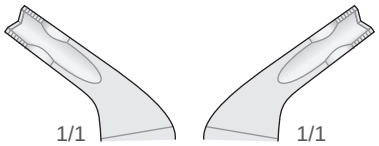


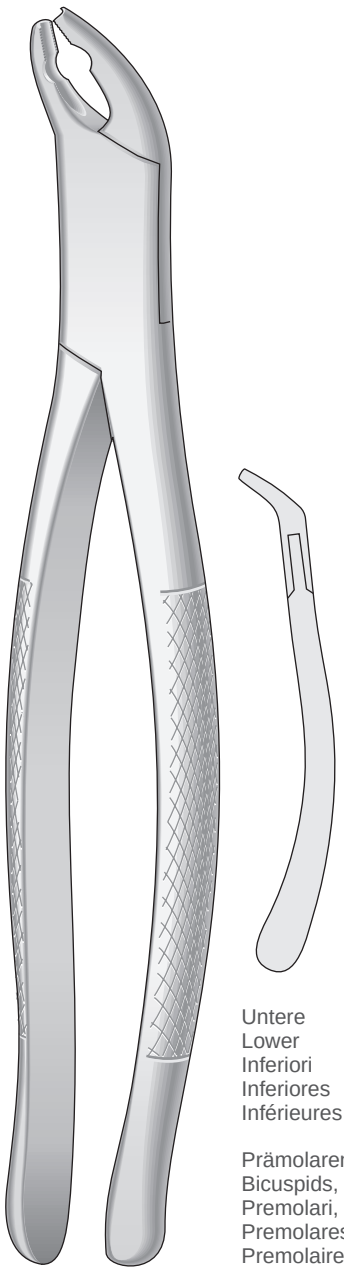


Obere
Upper
Superiori
Superiores
Supèrieures

Prämolaren, Schneidezähne und Wurzeln
Bicuspids, incisors and roots
Premolari, incisivi e radici
Premolares, incisivos y raices
Premolaires, incisives et racines

Fig. 150AS
13-470-150AS





Untere
Lower
Inferiori
Inferiores
Inférieures

Prämolaren, Schneidezähne und Wurzeln
Bicuspids, incisors and roots
Premolari, incisivi e radici
Premolares, incisivos y raices
Premolaires, incisives et racines

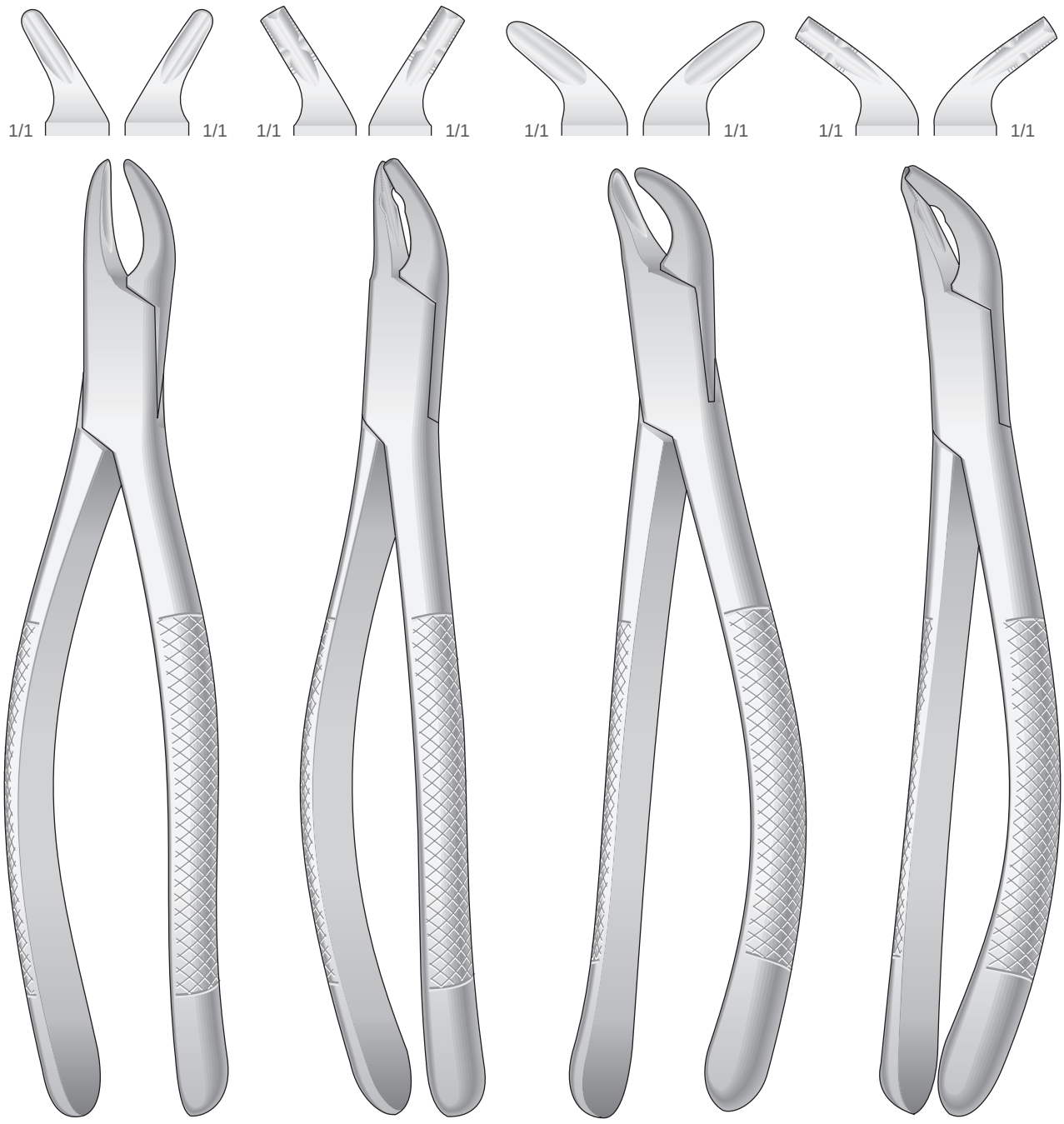
Fig. 151AS
13-480-151AS

Zahnzangen, Amerikanische Form
Extracting Forceps, American Pattern
Pinze per estrazione, Forma Americana
Pinzas da extracción, Forma Americana
Daviers, Forme Américaine

Für Kinder
For children
Per bambini
Para niños
Pour enfants

Obere - Upper
Superiori - Superiores
Supérieures

Untere - Lower
Inferiori - Inferiores
Inférieures



CRYER

Fig.150 S
13-490-150S

Fig.150 XAS
13-500-150XAS

CRYER

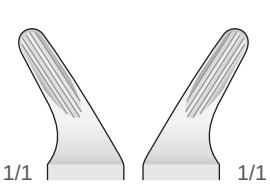
Fig.151 S
13-490-151S

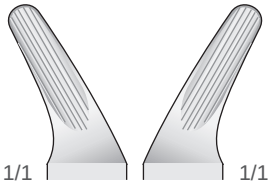
Fig.151 XAS
13-500-151XAS

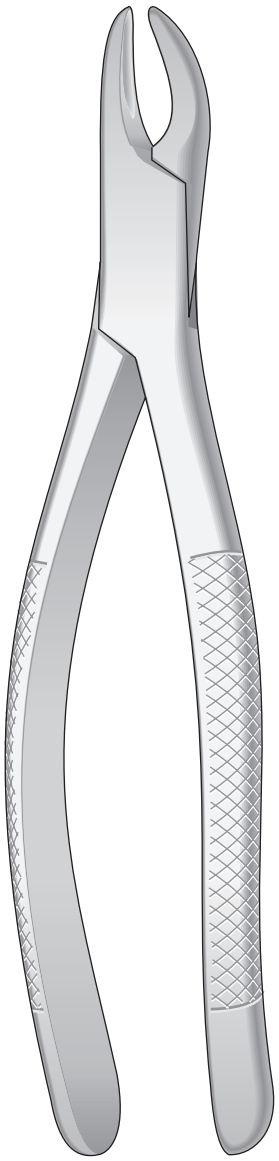
Zahnzangen, Amerikanische Form
Extracting Forceps, American Pattern
Pinze per estrazione, Forma Americana
Pinzas da extracción, Forma Americana
Daviers, Forme Américaine

Geriefte - Serrated - Striata - Estriadas - Striées

Obere Schneidezähne, Prämolaren, Wurzeln
Upper incisors, premolars, roots
Incisivi, premolari e radici superiori
Incisivos, premolares y raices superiores
Incisives, premolaires et racines supérieures









CRYER

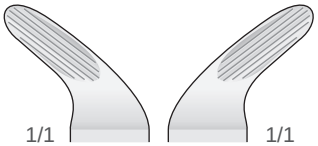
Fig. 150
13-510-150

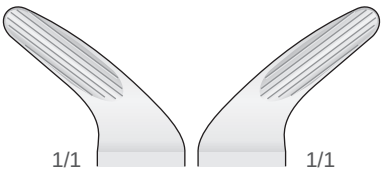
Für Erwachsene
For adults
Per adulti
Para adultos
Pour adults

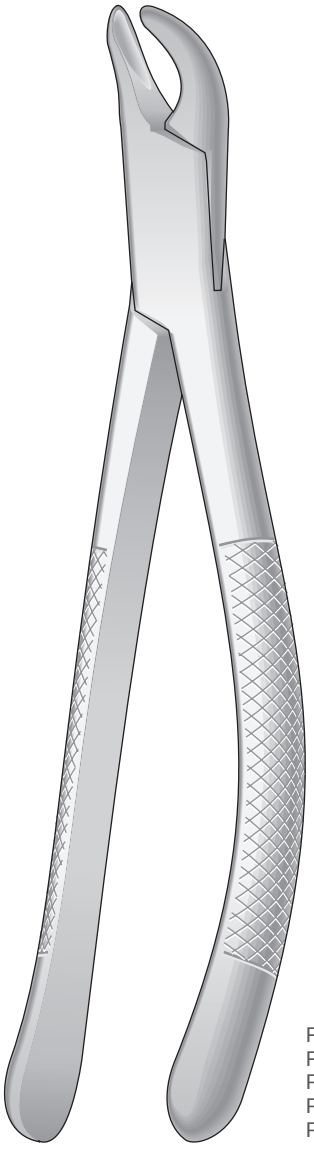
Für Kinder
For children
Per bambini
Para niños
Pour enfants

CRYER
Fig.150 S
13-510-150S

Untere Schneidezähne, Prämolaren, Wurzeln
Lower incisors, premolars, roots
Incisivi, premolari e radici inferiori
Incisivos, premolares y raices inferiores
Incisives, premolaires et racines inférieures









CRYER

Fig. 151
13-520-151

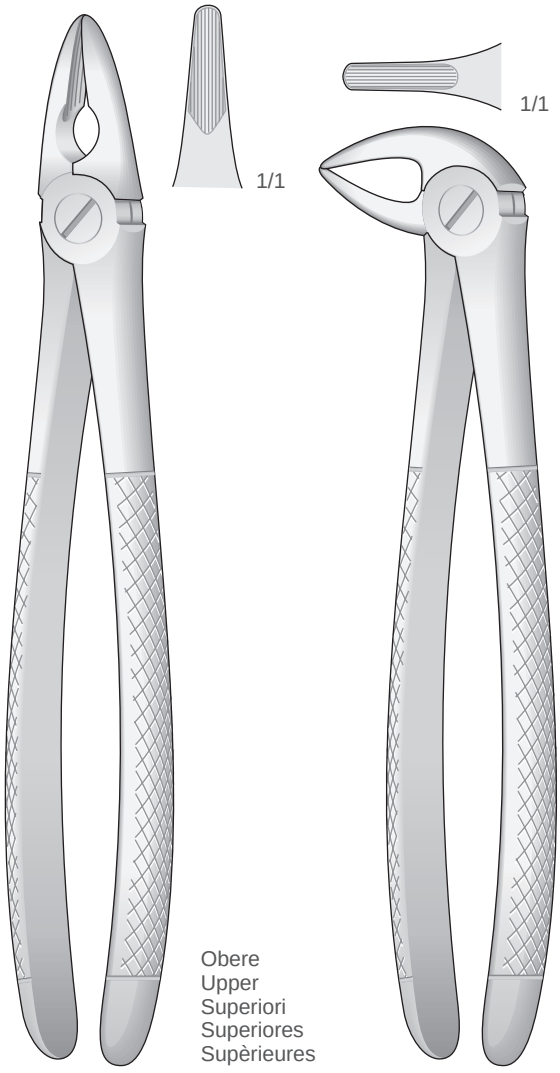
Für Erwachsene
For adults
Per adulti
Para adultos
Pour adults

Für Kinder
For children
Per bambini
Para niños
Pour enfants

CRYER
Fig.151 S
13-520-151S

Zahnzangen
Extracting Forceps
Pinze per estrazione
Pinzas da extracción
Daviers

Schneidezähne, Eckzähne, Wurzeln
Incisors, bicuspids and roots
Incisivi, canini e radici
Incisivos, caninos y raices
Incisives, canines et racines



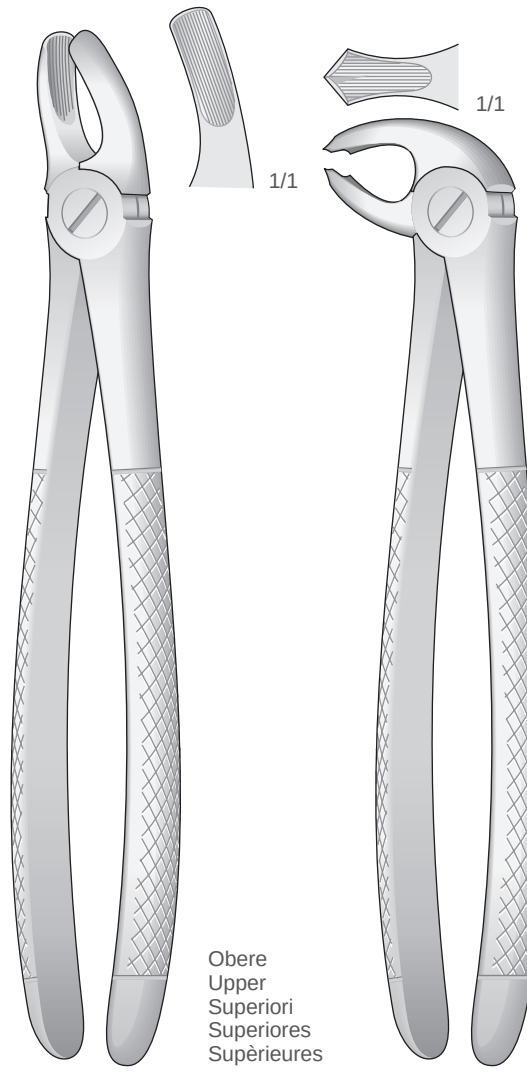
Obere
Upper
Superiori
Superiores
Supèrieures

Untere
Lower
Inferiori
Inferiores
Infèrieures

MEAD
13-530-1

MEAD
13-530-3

Molaren
Molars
Molari
Molares
Molaires



Obere
Upper
Superiori
Superiores
Supèrieures

Untere
Lower
Inferiori
Inferiores
Infèrieures

MEAD
13-530-2

MEAD
13-530-4

Kinderzahnzangen, Amerikanische Form
Extracting Forceps for children, American Pattern
Pinze per estrazione per bambini, Forma Americana
Forceps dentales para niños, Forma Americana
Daviers pour enfants, Forme Américaine

Molaren
Pedo Lower Molars
Molari
Molares
Molaires

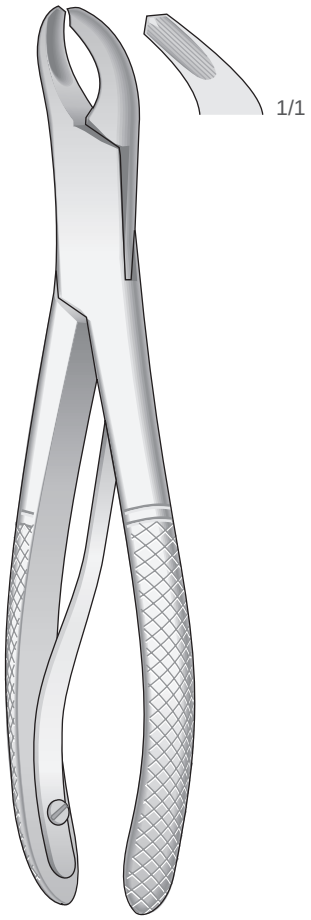


Fig. 17SK
13-540-17SK

Molaren
Pedo Lower Molars
Molari
Molares
Molaires

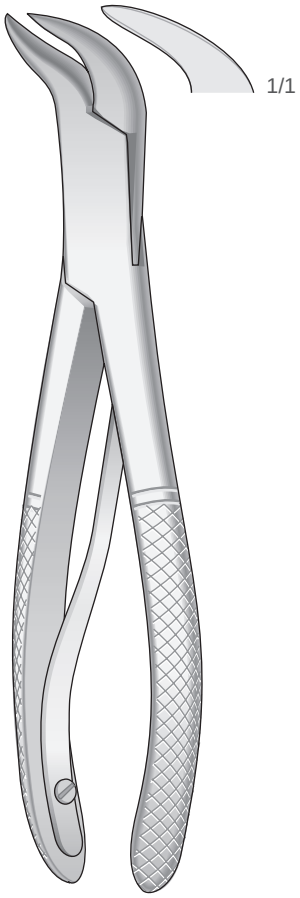


Fig. 23SK
13-550-23SK

Zähne und wurzeln
Pedo upper incisors
Bicuspids and roots
Denti e radici
Dientes y raíces
Dentes et racines

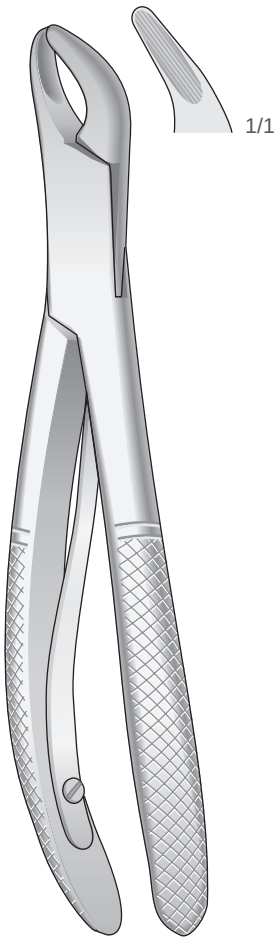


Fig. 150SK
13-560-150SK

Zähne und wurzeln
Pedo lower incisors
Bicuspids and roots
Denti e radici
Dientes y raíces
Dentes et racines

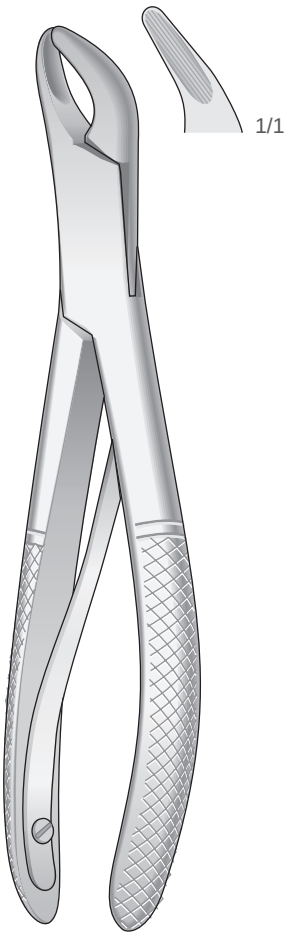


Fig. 151SK
13-570-151SK

Kinderzahnzangen
Extracting Forceps for children
Pinze per estrazione per bambini
Forceps dentales para niños
Daviers pour enfants

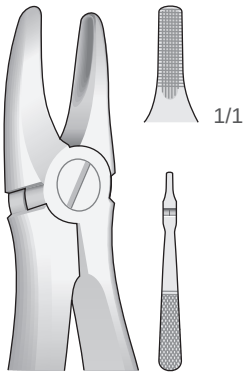


Fig. 137
13-580-137

Obere Schneidezähne
Upper Incisors Incisivi superiori Incisivos superiores Incisives supérieures

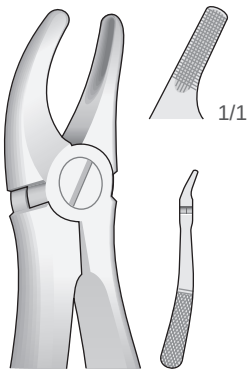
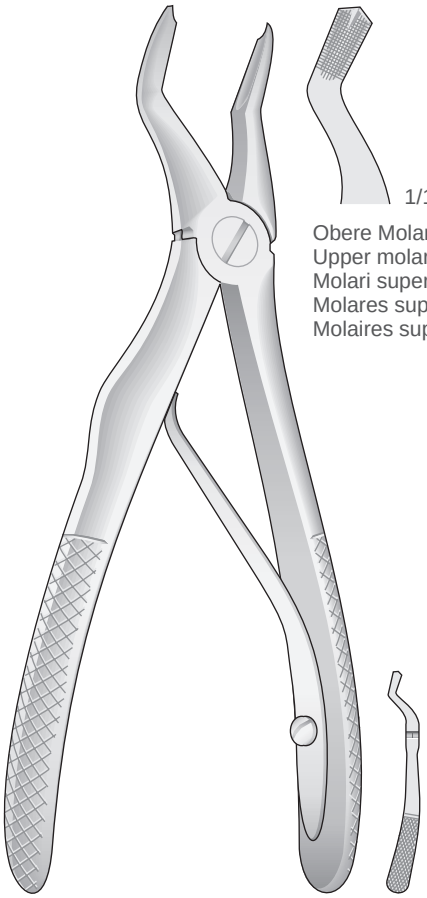


Fig. 139
13-580-139

Obere Prämolaren
Upper Premolars
Premolari superiori
Premolares superiores
Prémolaires supérieures



Obere Molaren
Upper molars
Molari superiori
Molares superiores
Molaires supérieures

13-580-3

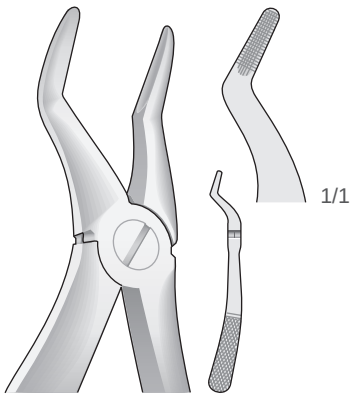


Fig. 51S
13-580-51S

Obere Wurzeln
Upper roots
Radici superiori
Raíces superiores
Racines supérieures

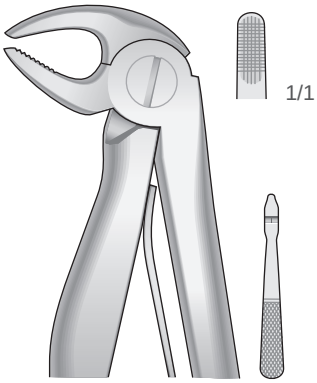


Fig. 5
13-580-5

Untere Schneidezähne
Lower incisors Incisivi inferiori Incisivos inferiores Incisives inférieures

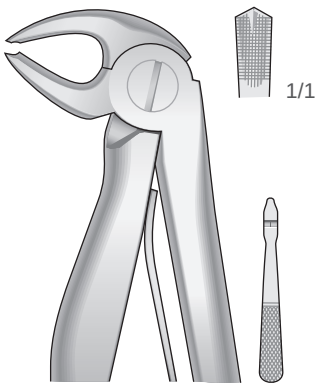


Fig. 6

13-580-6

Untere Molaren
Lower Molars
Molari inferiori
Molares inferiores
Molaires inférieures

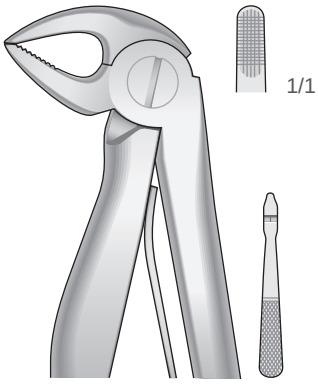
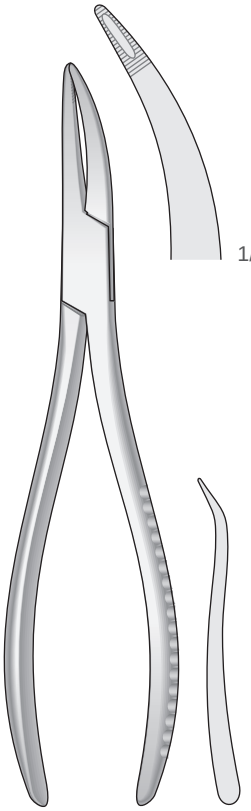


Fig. 7

13-580-7

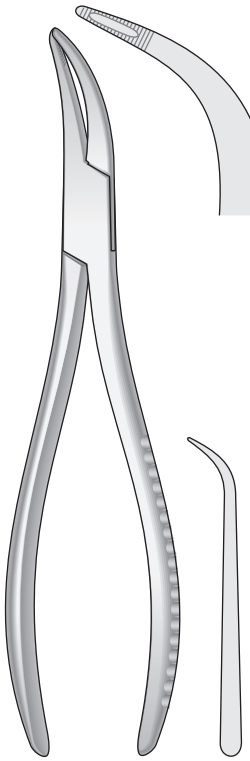
Untere Wurzeln
Lower roots
Radici inferiori
Raíces inferiores
Racines inférieures

Zahnzangen
Extracting Forceps
Pinze per estrazione
Pinzas da extracción
Daviers



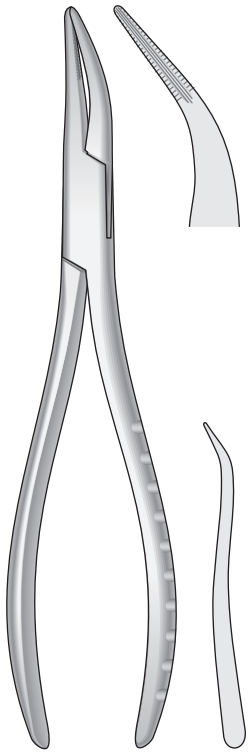
Obere Wurzeln, Universal
Upper roots, Universal
Radici superiori, Universale
Raices superiores, Universal
Racines superieures, Universel

WITZEL
170 mm
13-590-17



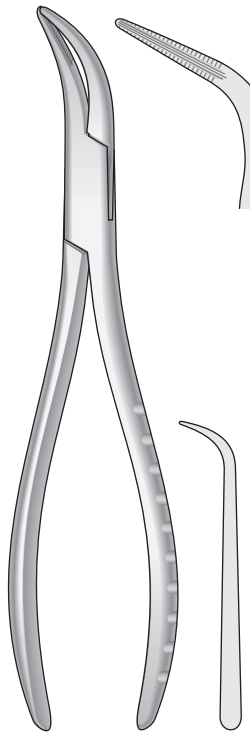
Untere Wurzeln, Universal
Lower roots, Universal
Radici inferiori, Universale
Raices inferiores, Universal
Racines inferieures, Universel

WITZEL
165 mm
13-590-16



Obere Wurzeln, Universal
Upper roots, Universal
Radici superiori, Universale
Raices superiores, Universal
Racines superieures, Universel

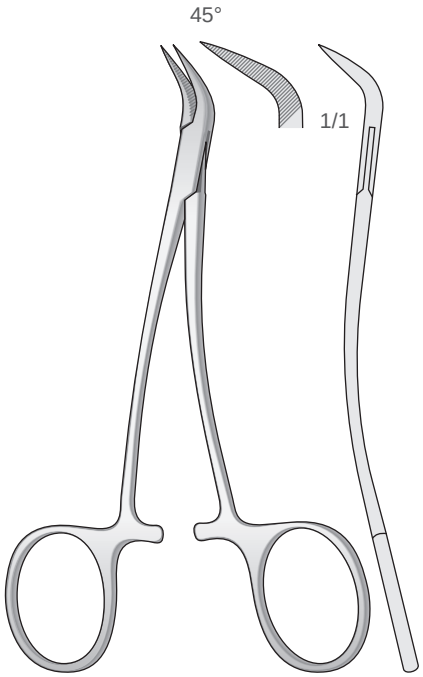
165 mm
13-600-01



Untere Wurzeln, Universal
Lower roots, Universal
Radici inferiori, Universale
Raices inferiores, Universal
Racines inferieures, Universel

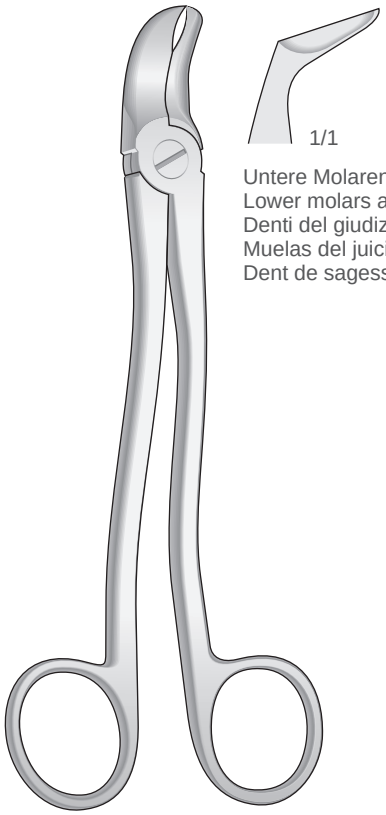
160 mm
13-600-02

Wurzelfragmentinstrumente
Root Fragment Forceps
Strumenti per frammenti di radici
Instrumentos para fragmentos de raíces
Instruments pour fragments de racines



PEET

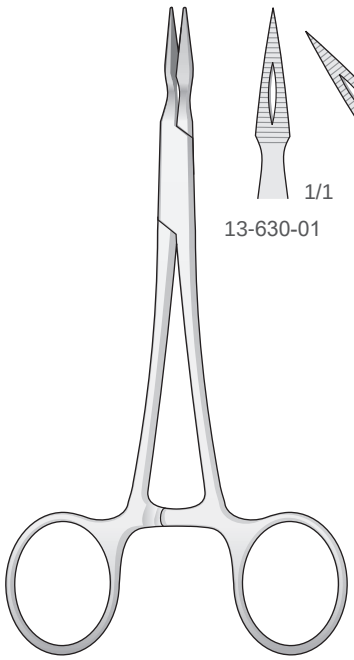
120 mm
13-610-12



Untere Molaren und Weisheitszähne
Lower molars and wisdom teeths
Denti del giudizio e molari inferiori
Muelas del juicio y molares inferiores
Dent de sagesse et molaires inférieures

175 mm
13-620-17

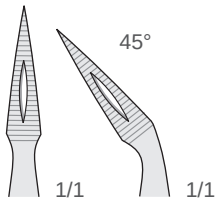
Wurzelfragmente
Root fragments
Frammenti di radici
Fragmentos de raices
Fragments de racines



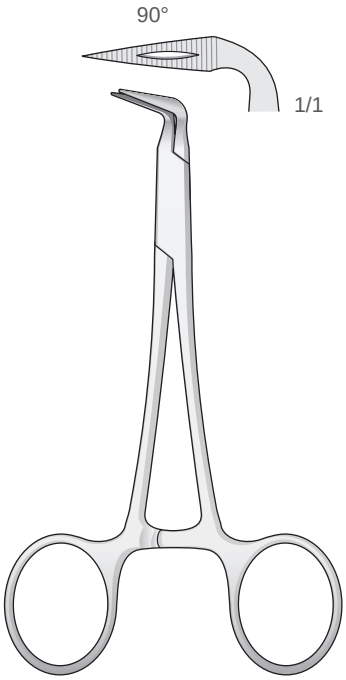
STIEGLITZ

140 mm

13-630-14



13-630-01 13-630-02

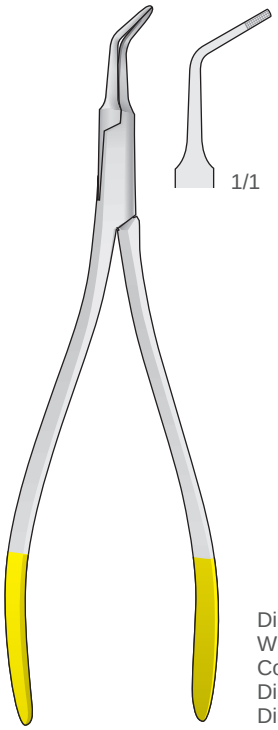


STIEGLITZ

120 mm

13-640-12

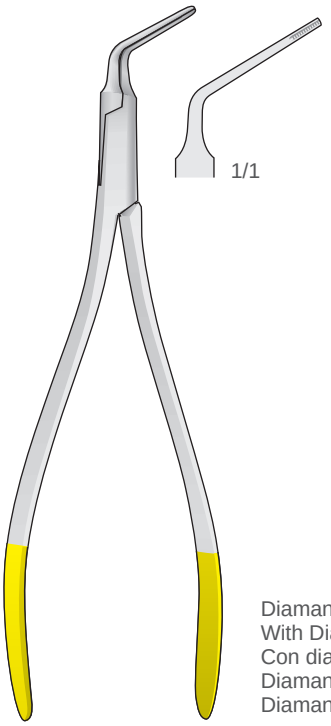
Wurzelfragmentinstrumente
Root Fragment Forceps
Strumenti per frammenti di radici
Instrumentos para fragmentos de raíces
Instruments pour fragments de racines



Diamantiert
With Diamond
Con diamante
Diamantada
Diamantées

130 mm

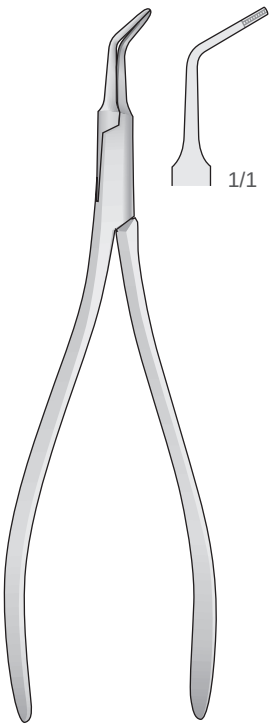
13-650-01



Diamantiert
With Diamond
Con diamante
Diamantada
Diamantées

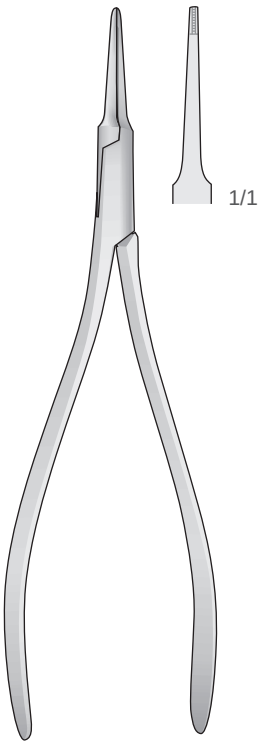
130 mm

13-650-02



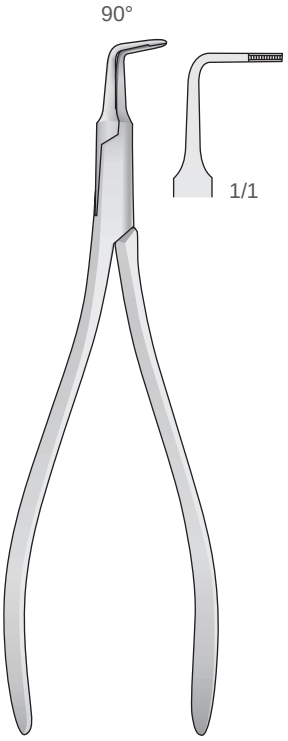
130 mm

13-660-01



130 mm

13-660-02



125 mm

13-660-03

VITAL

Surgical Instruments

Empowering medical supply chains worldwide

CONTACT

+44 7343 068388
sam@vitalsurgical.co.uk
vitalsurgical.co.uk

UNITED KINGDOM · OEM & PRIVATE LABEL · GLOBAL SUPPLY

© 2026 Vital Surgical Instruments